Prostate and Seminal Vesicles Sagittal Section



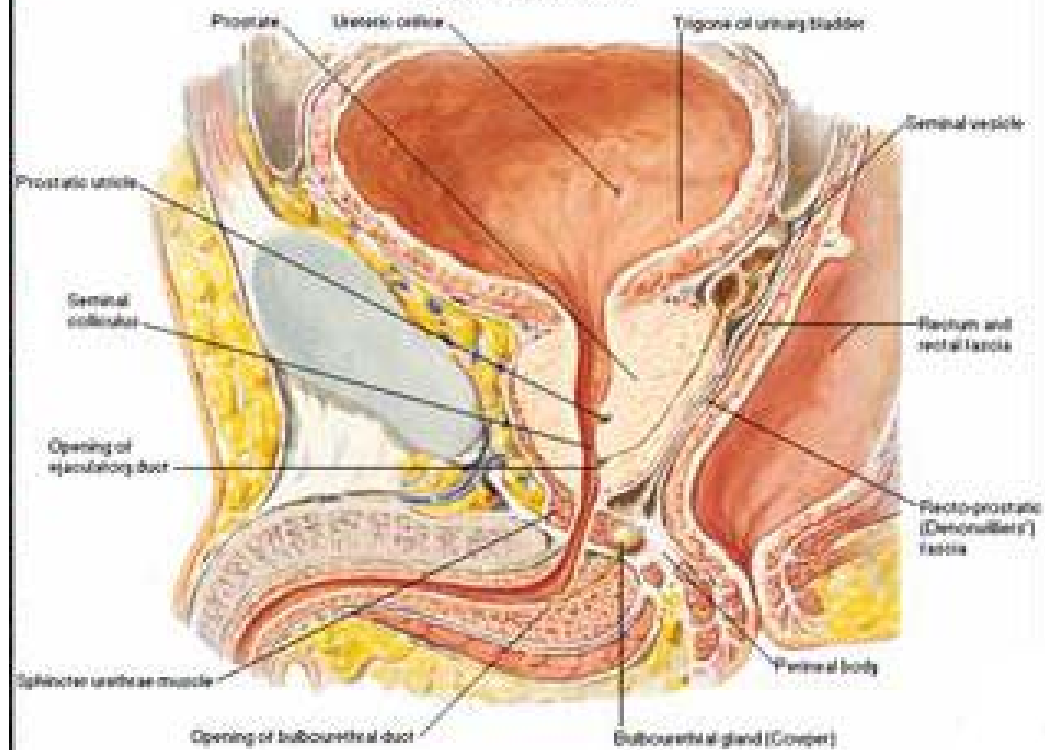

Prostate and Seminal Vesicles Frontal Section

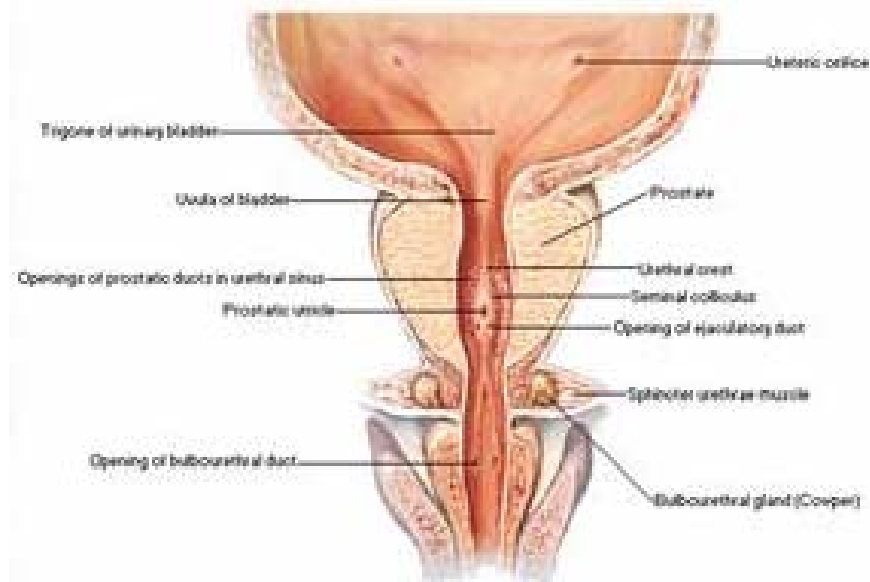

Bulbar part of spongy urethra schematically extended

Prostate and Seminal Vesicles Posterior View

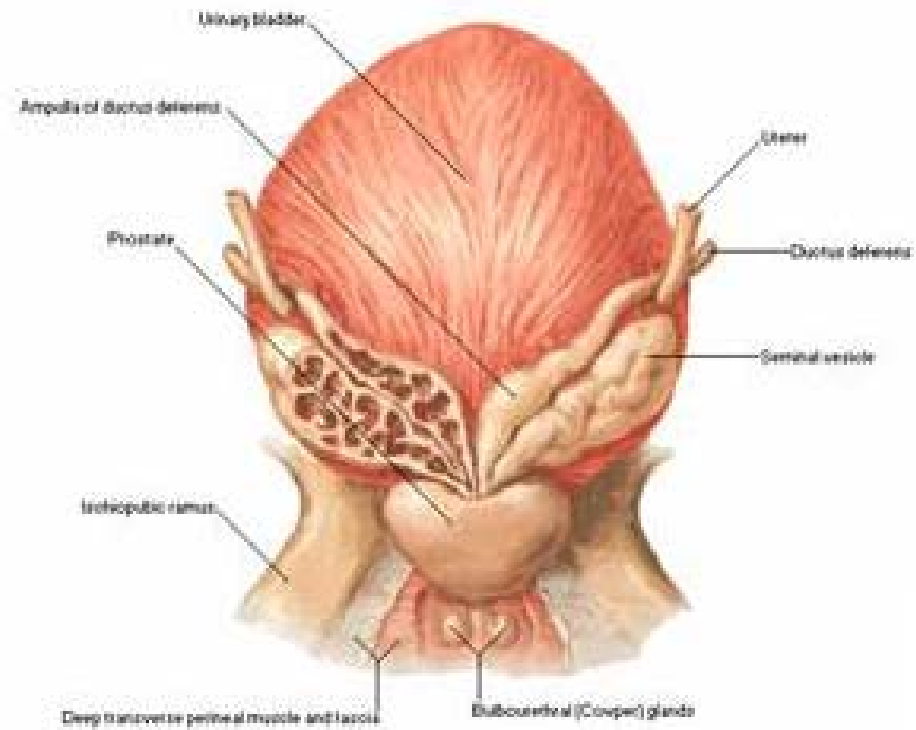

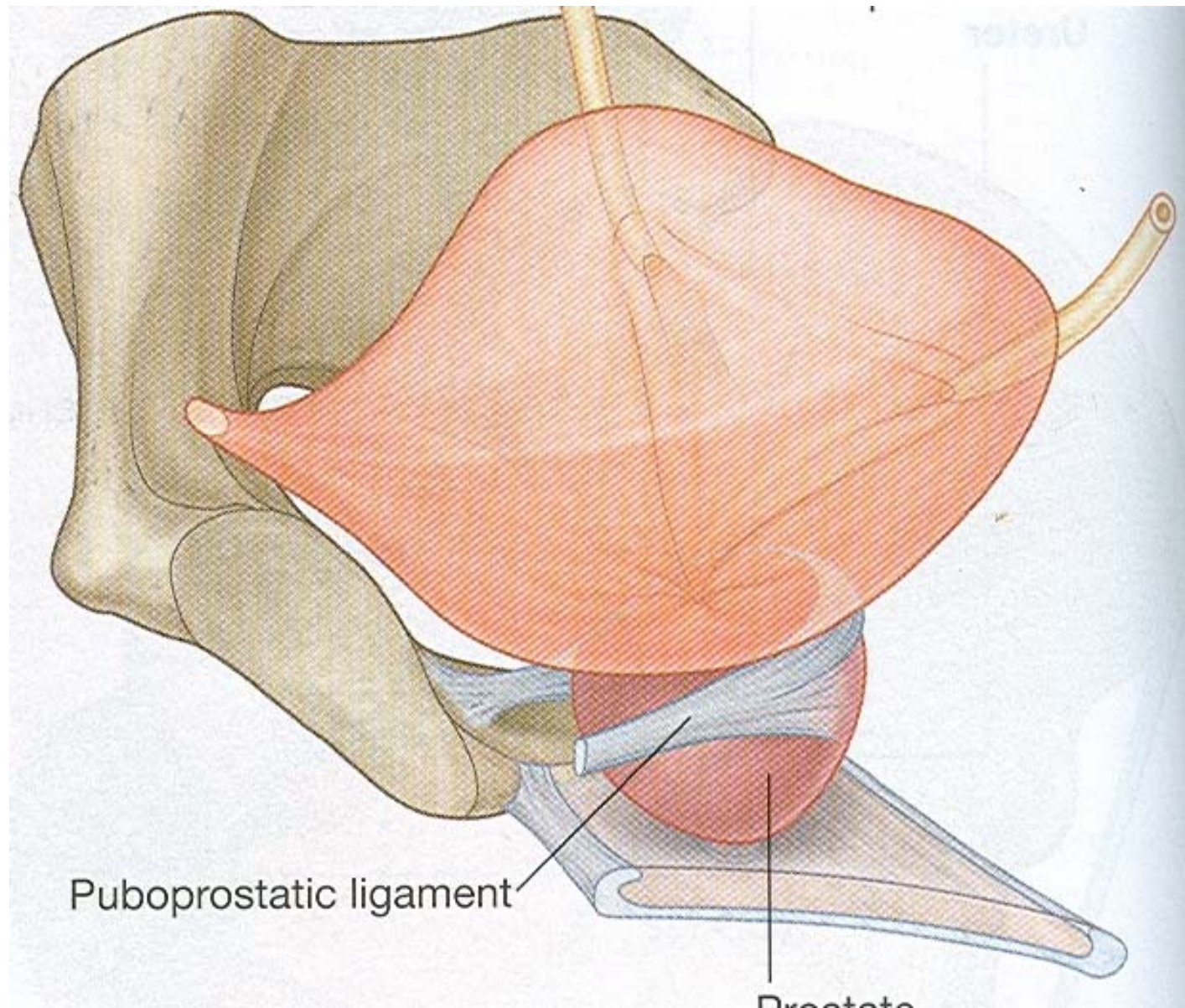

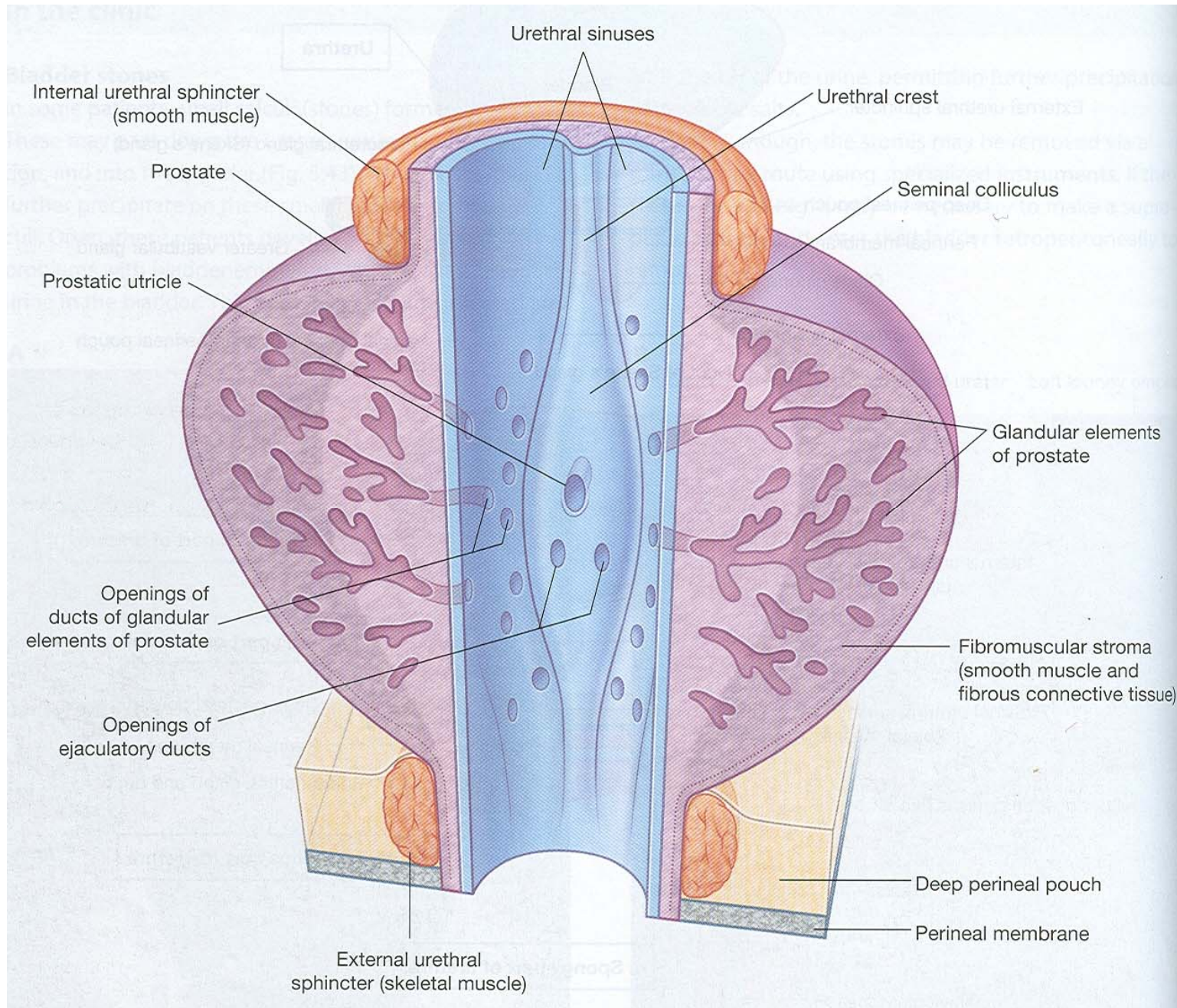

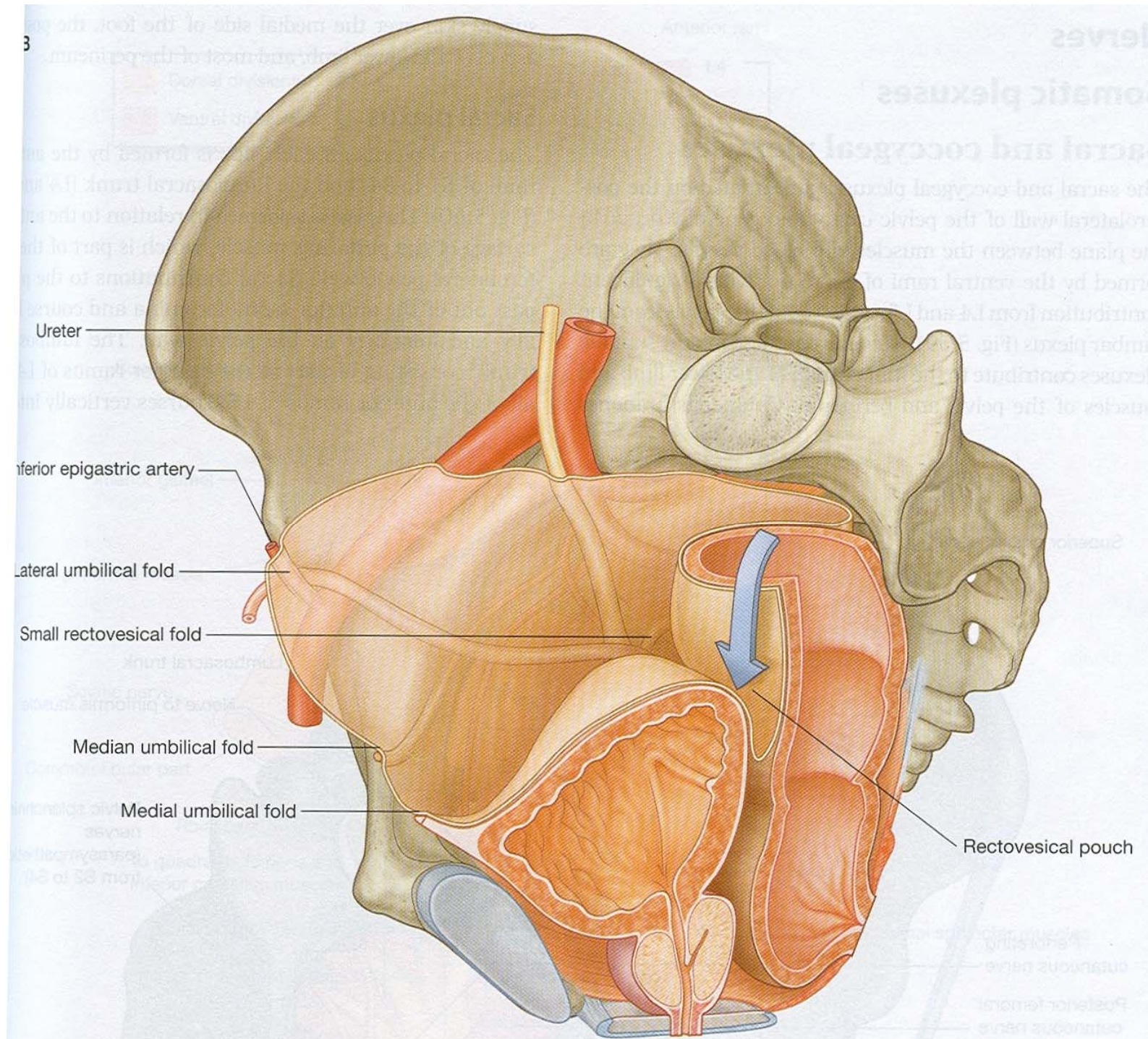

A



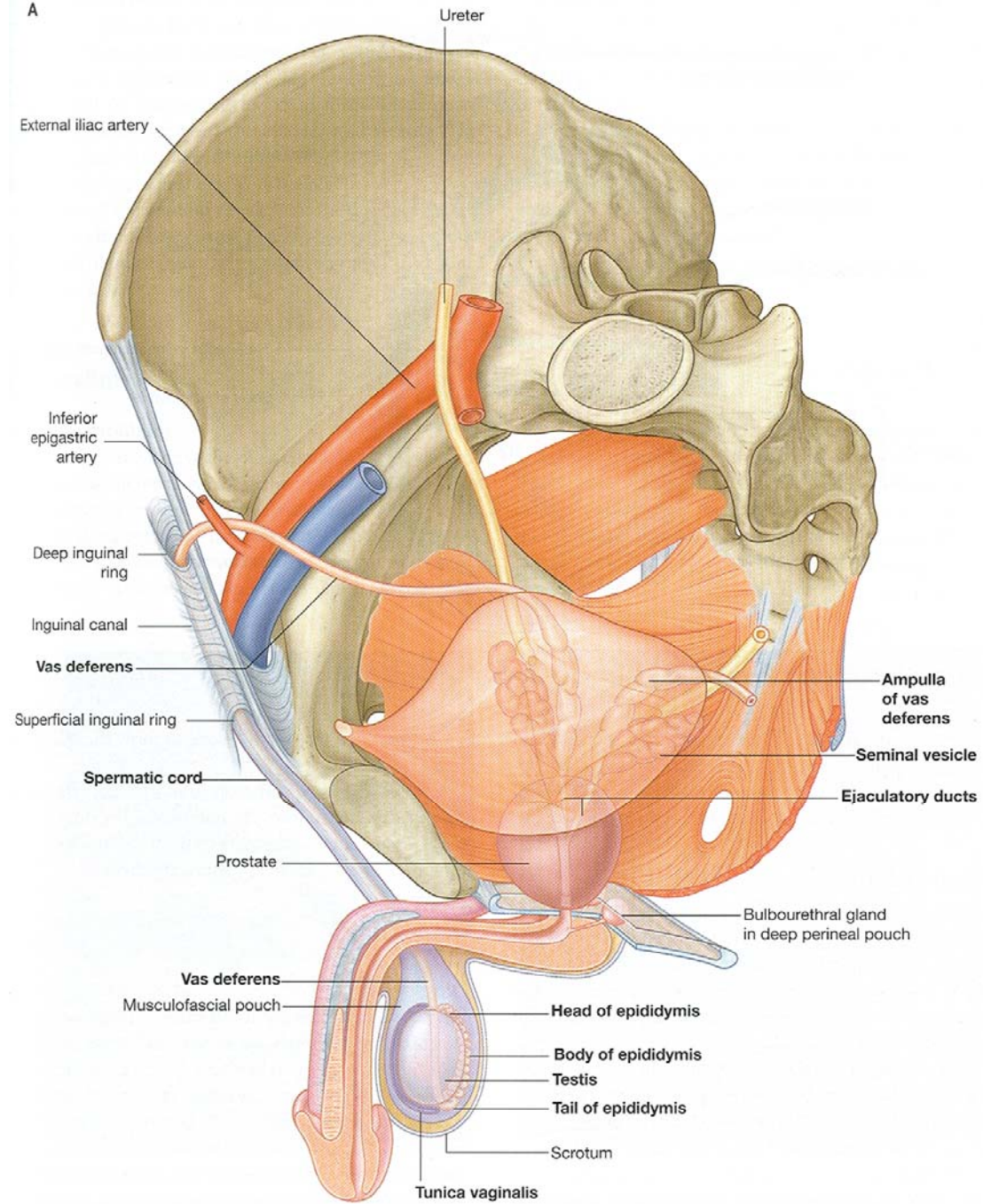

Urethra Male

