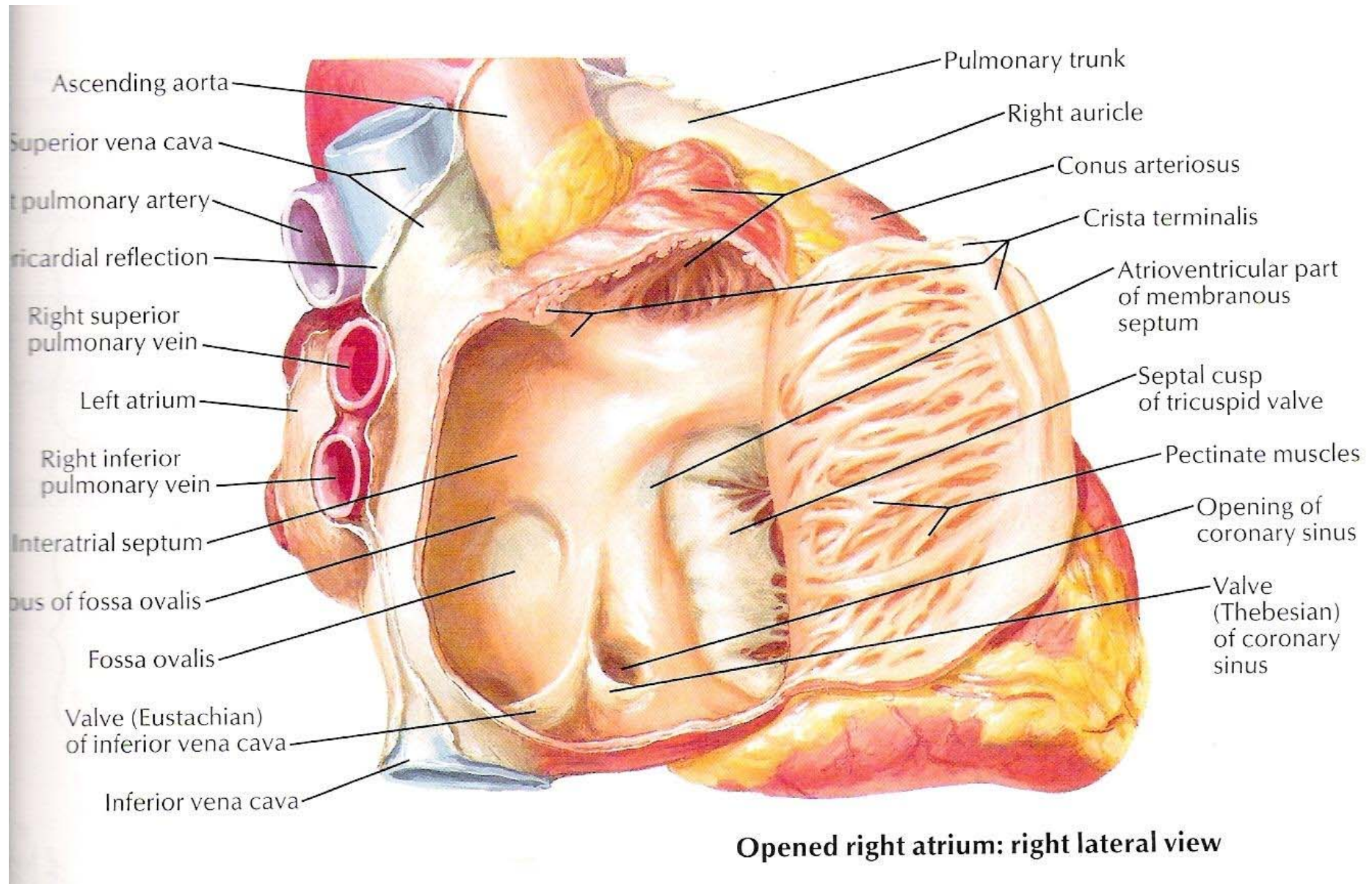
Opened right atrium: right lateral view

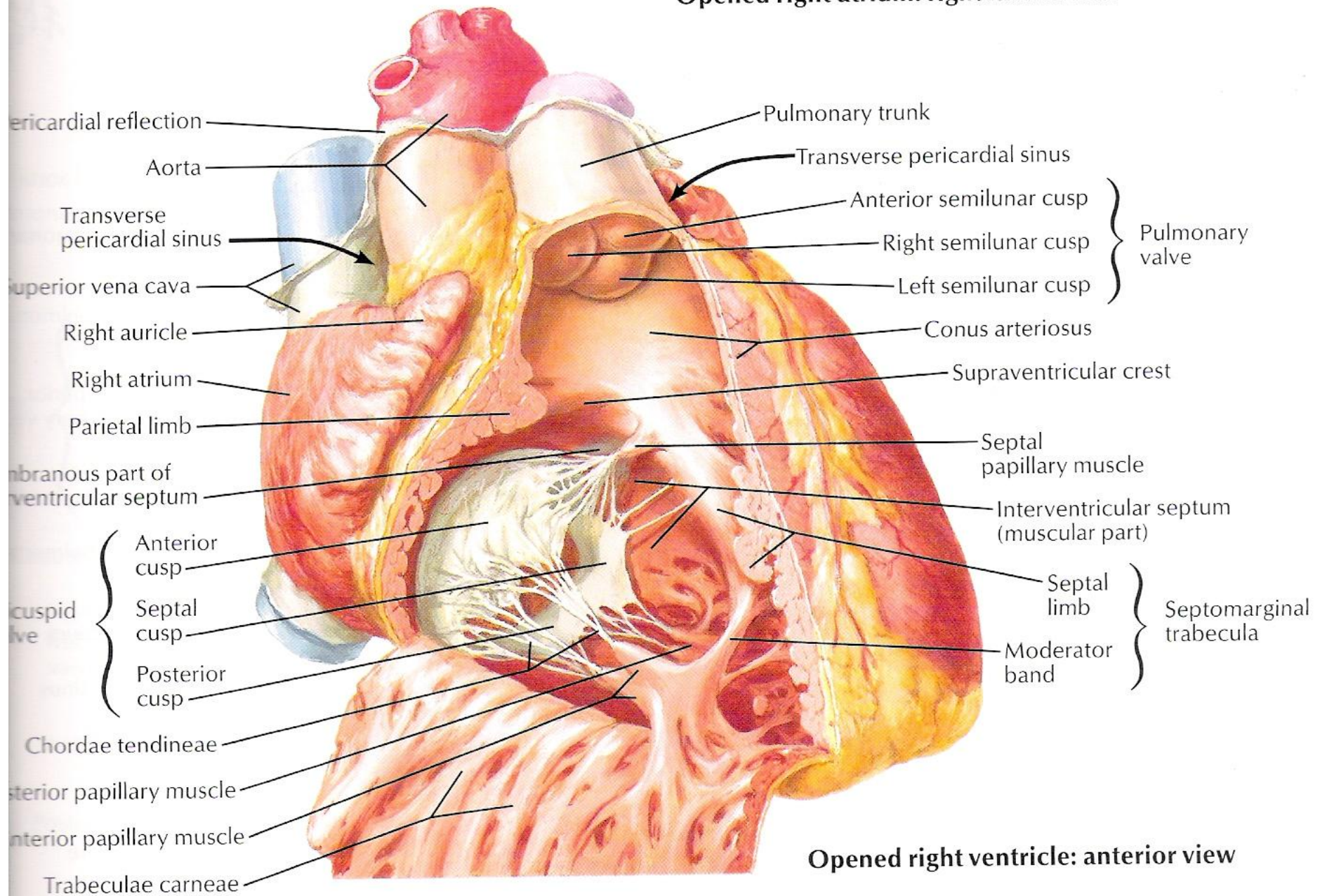

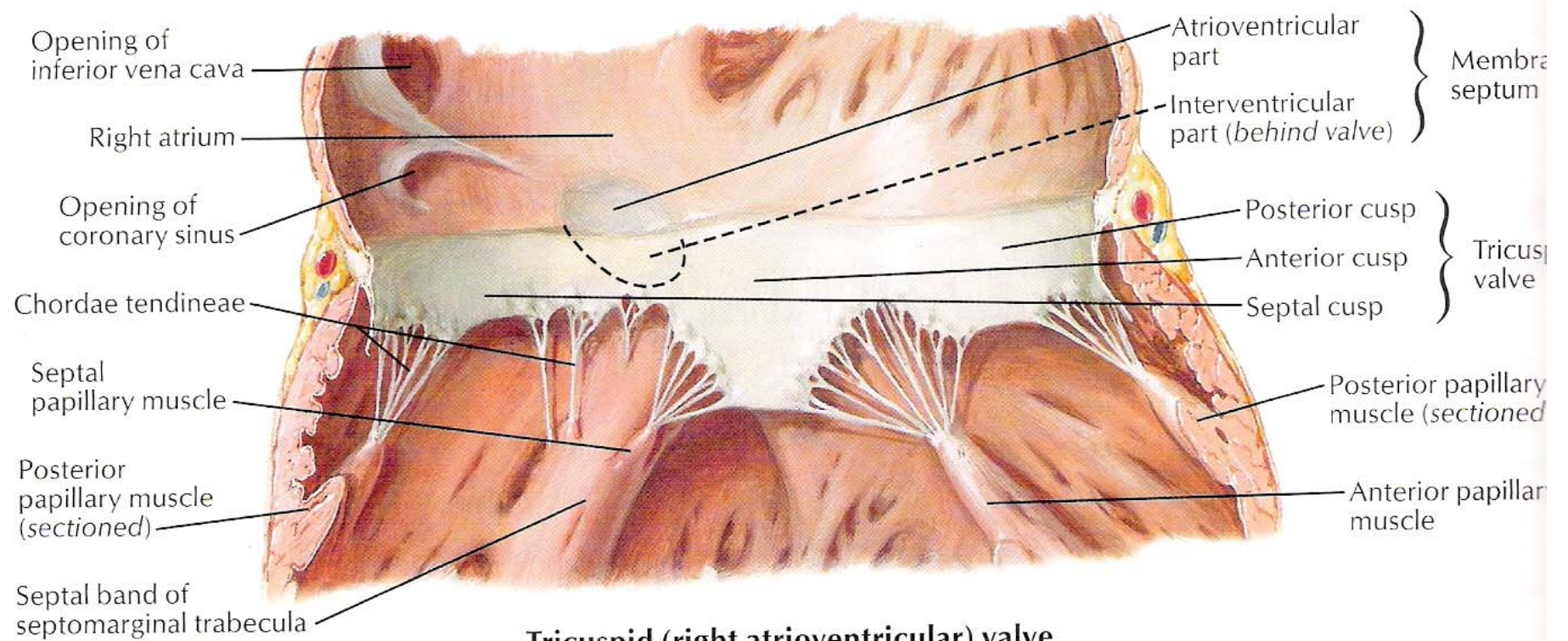

Tricuspid (right atrioventricular) valve

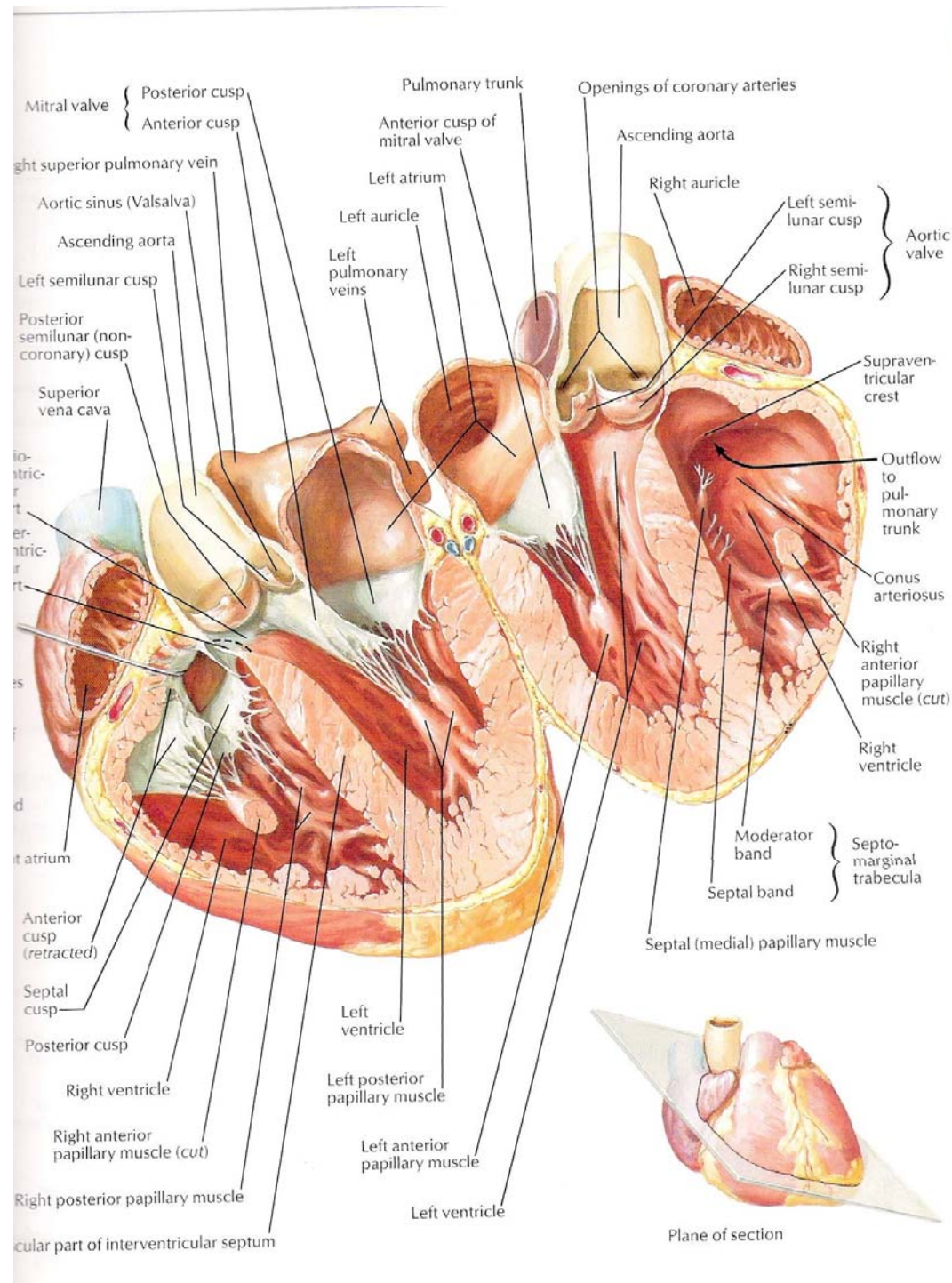

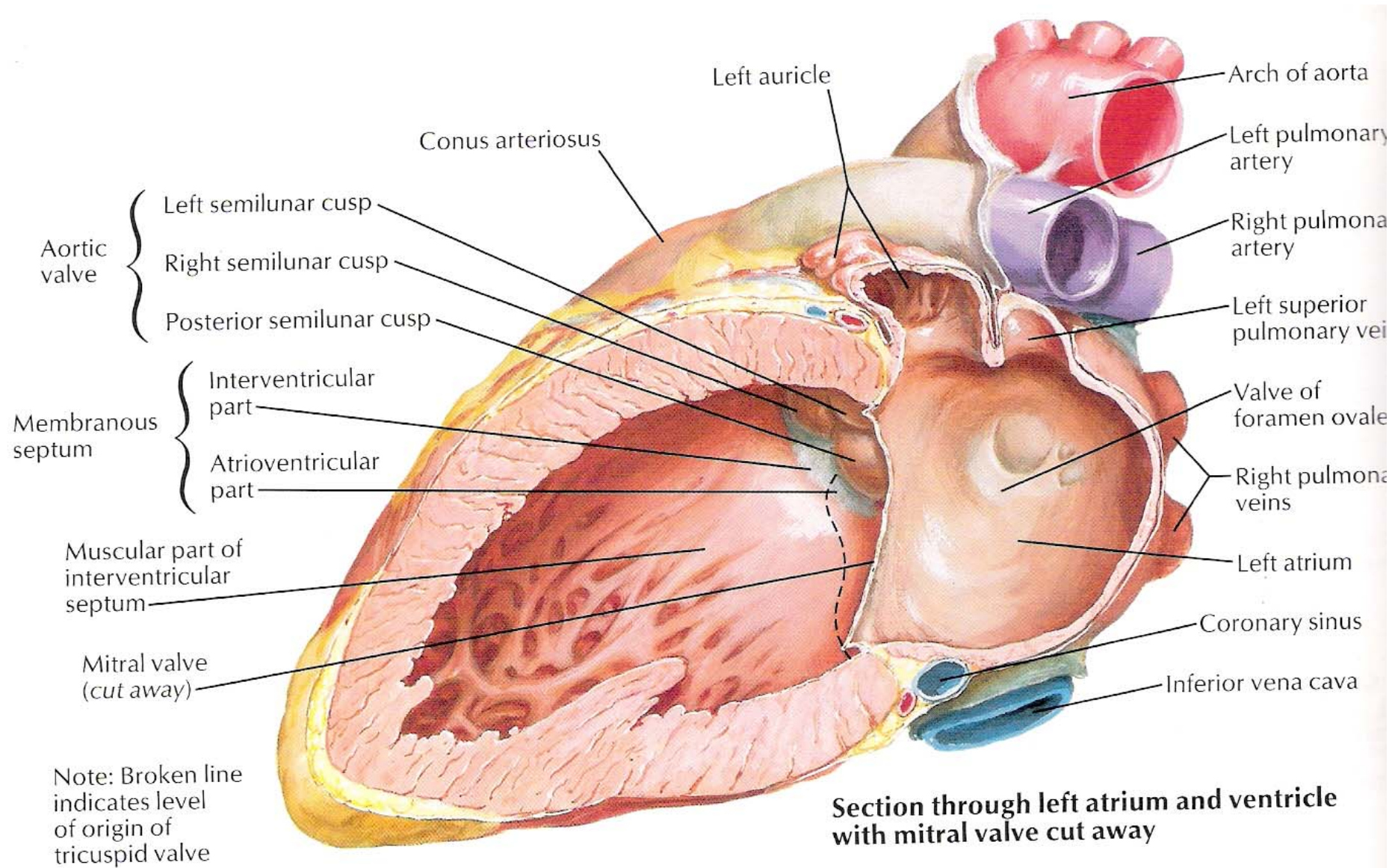

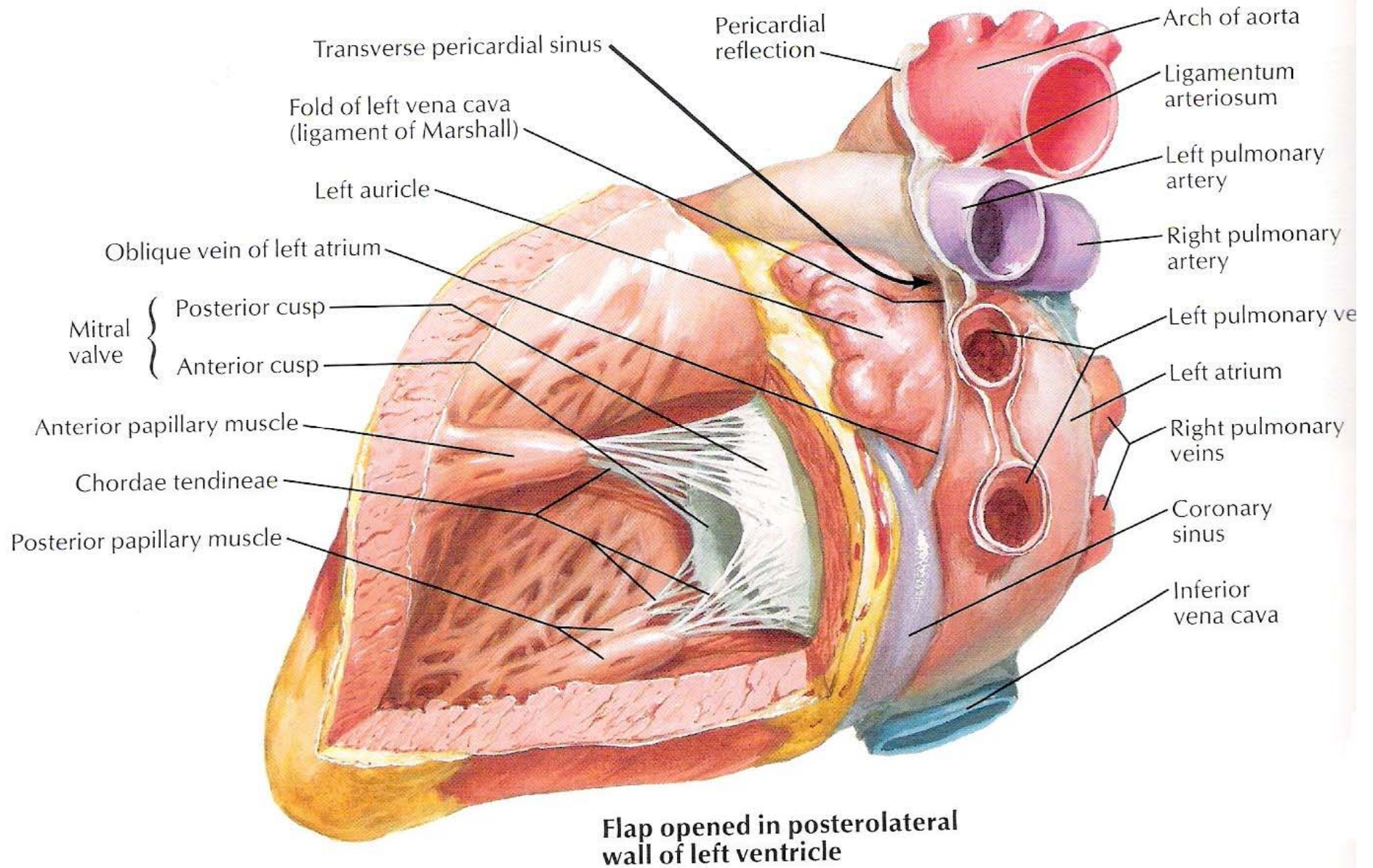

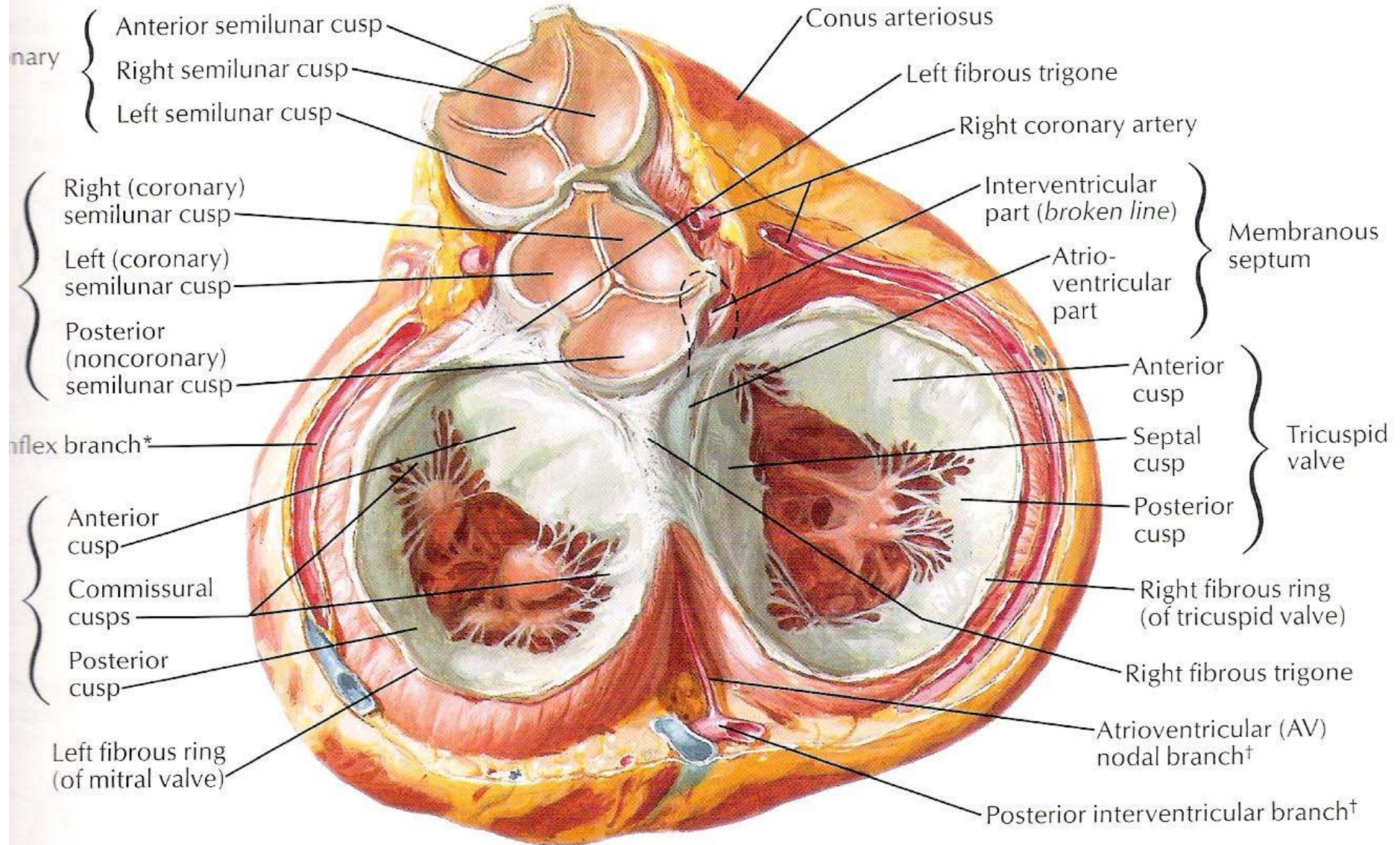

**Heart in diastole:
viewed from base with atria removed**



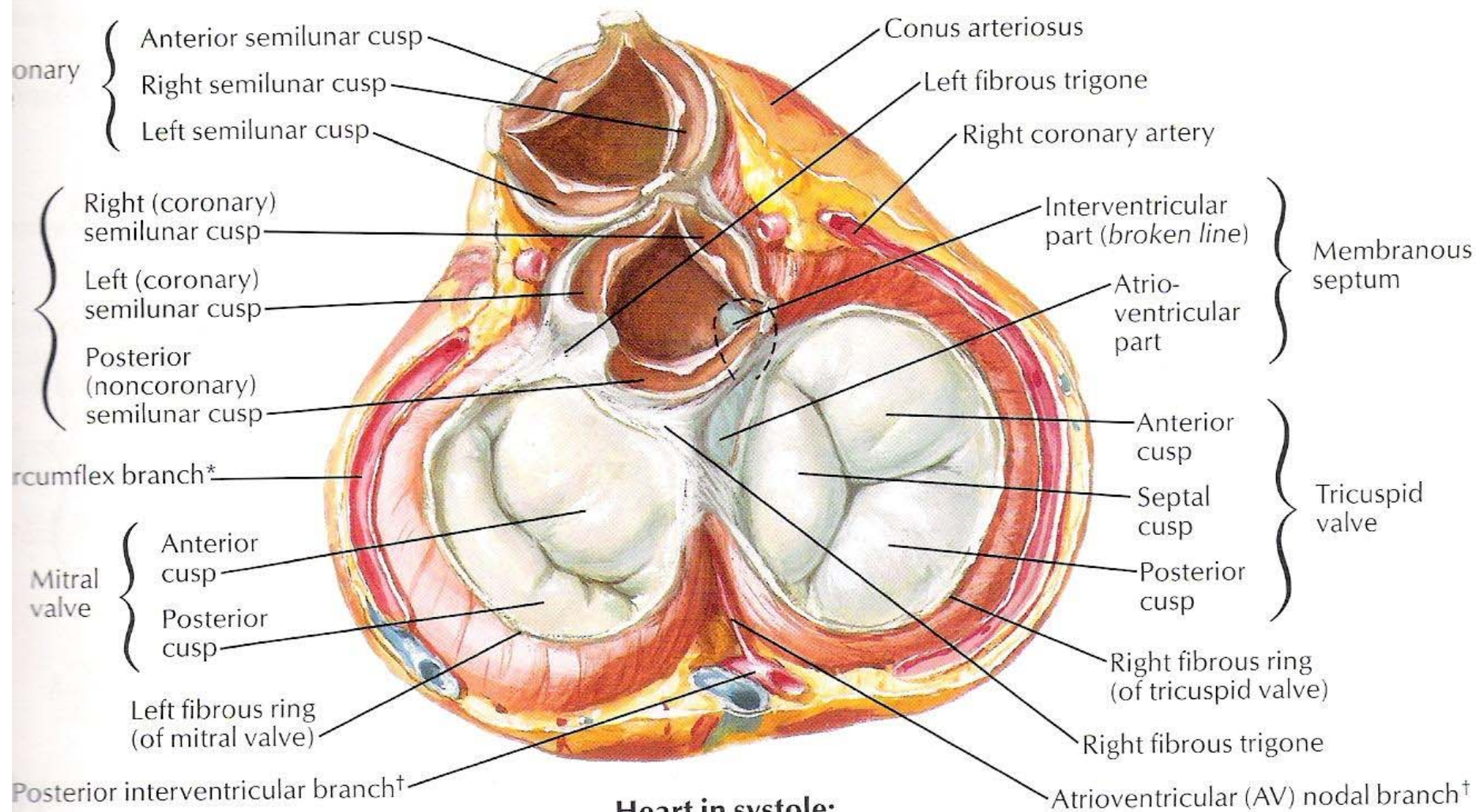

**Heart in systole:
viewed from base with atria removed**

Left coronary artery
Right coronary artery

