**A**



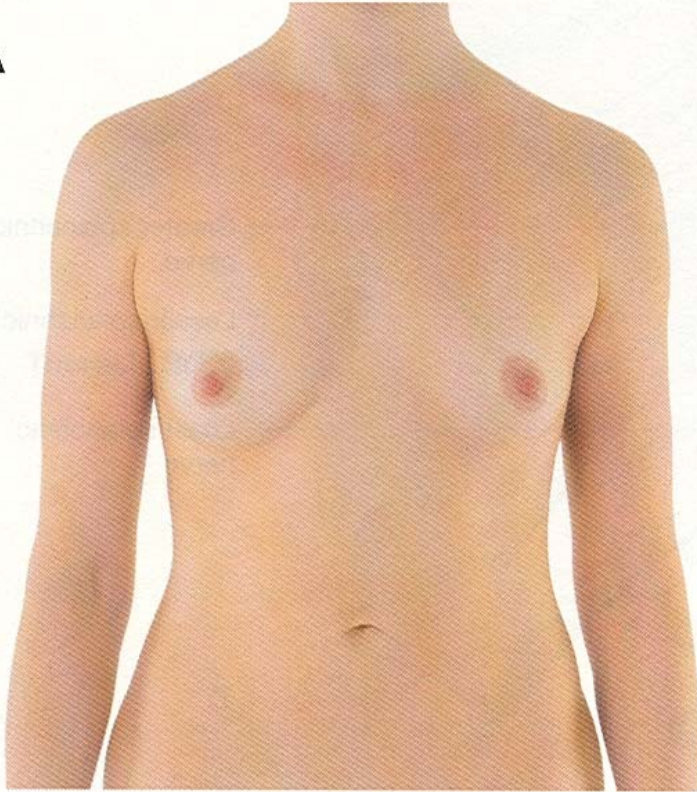

**B**



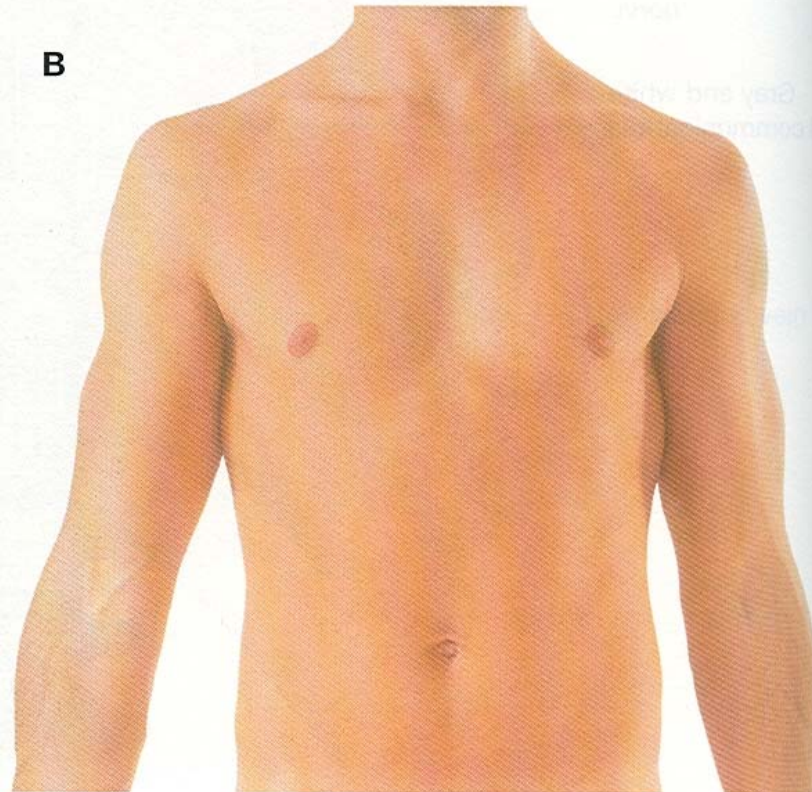

# **Bony Framework of Thorax**

## *Anterior View*







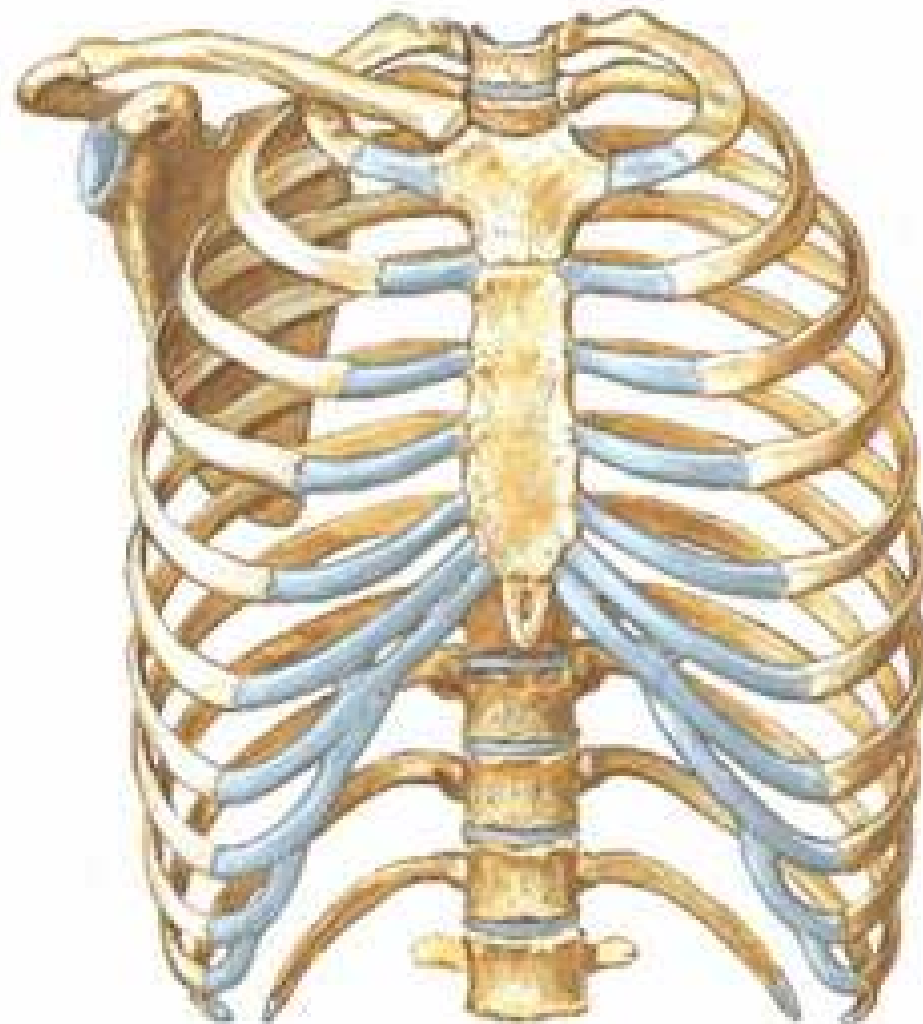

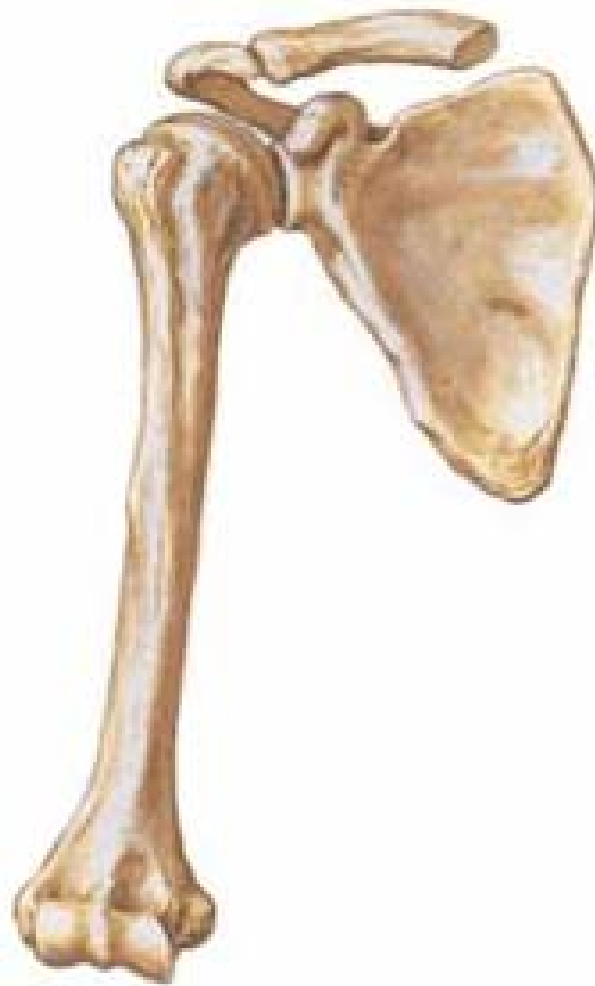

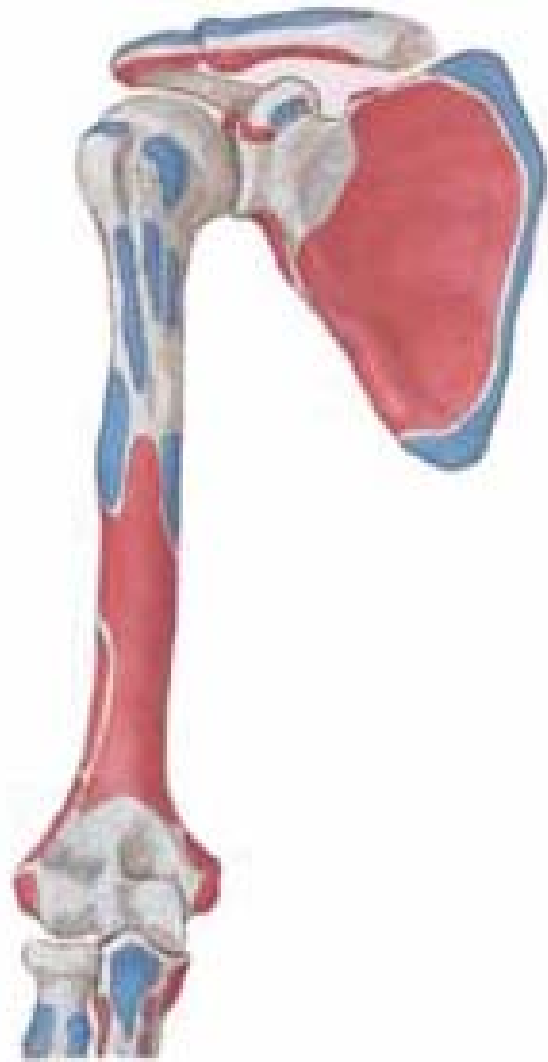

## Right Clavicle - Features





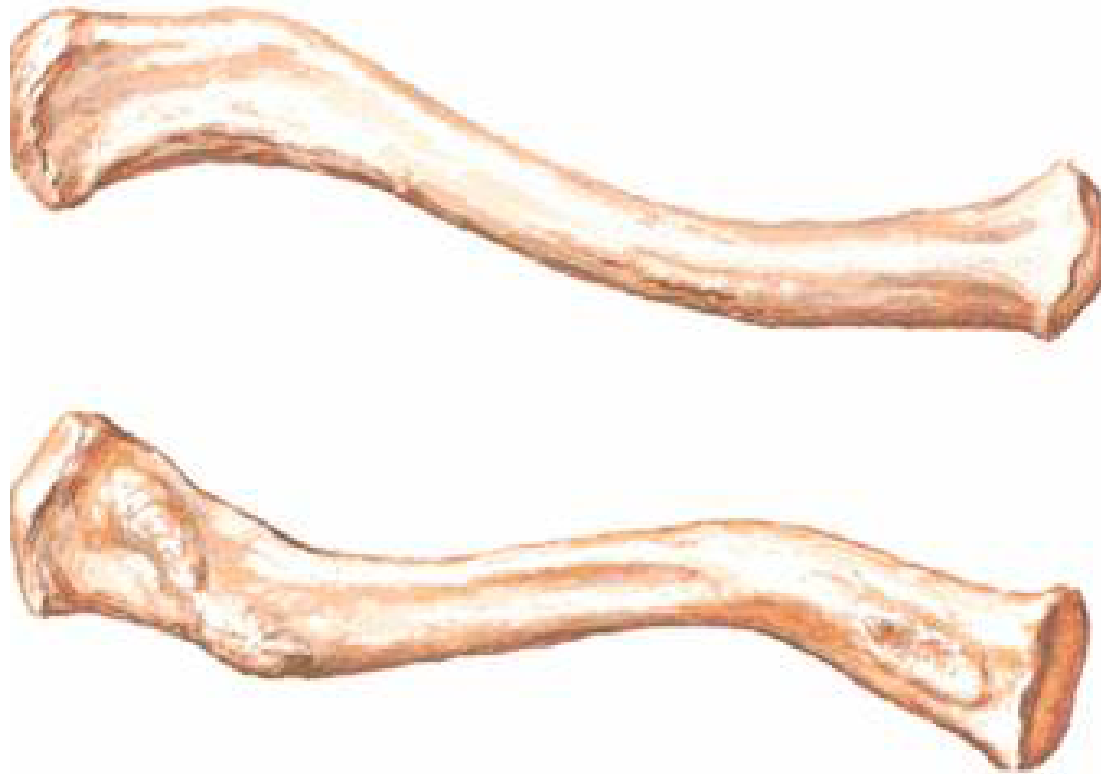

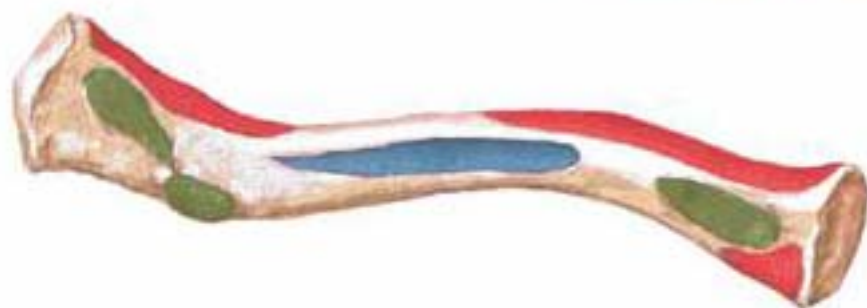

# MUSCLES OF PECTORAL REGION

- PLATYSMA – lies in s/f (subcutaneous muscle), not included in the pectoral region

ORIGIN-deep fascia over the P. MAJOR  
& anterior part of DELTOID

INSERTION-low. border of mandible &  
blends with the muscles on  
the face

ACTION- tenses the skin

NERVE SUPPLY- cervical branch of facial nerve

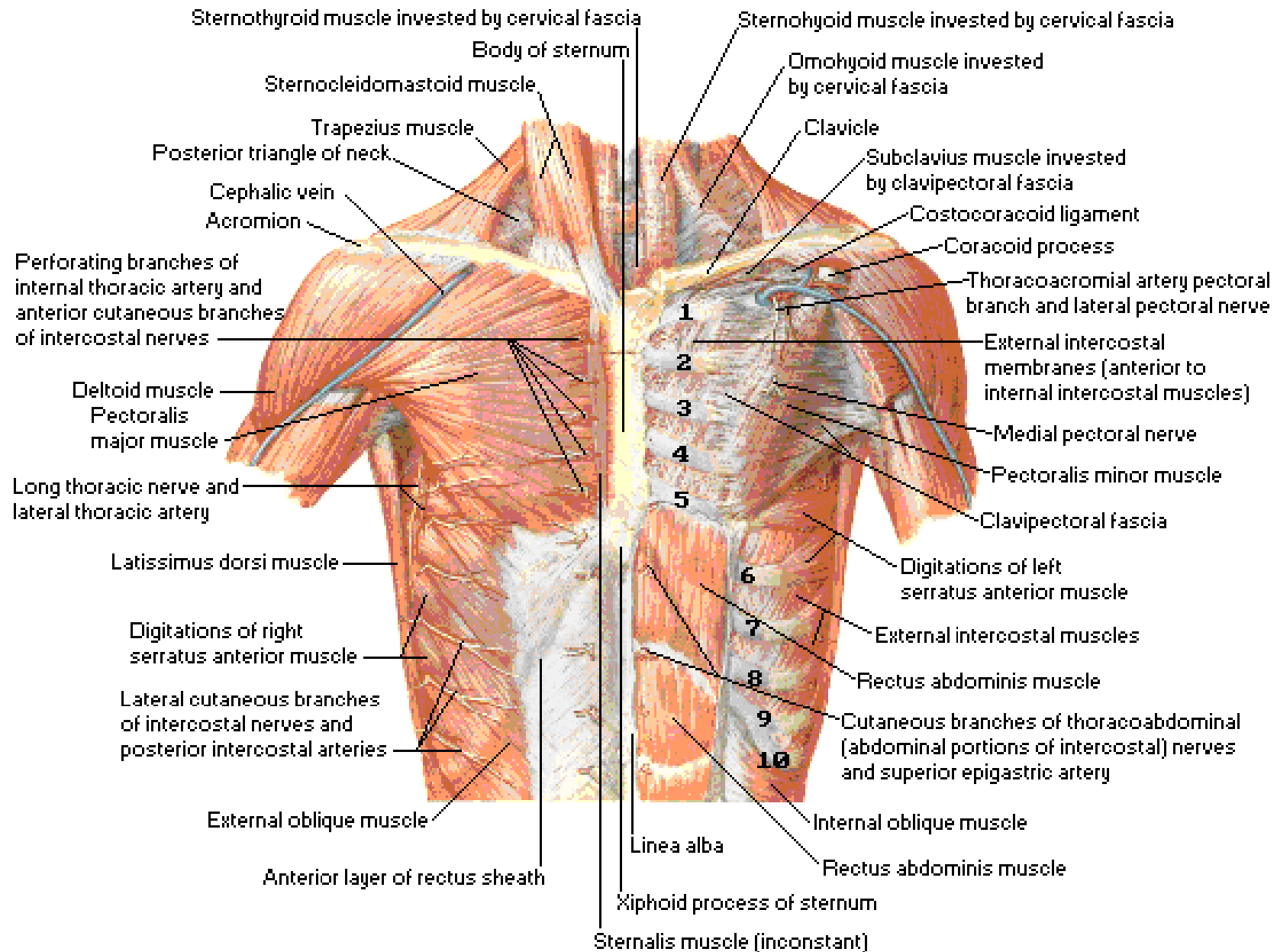

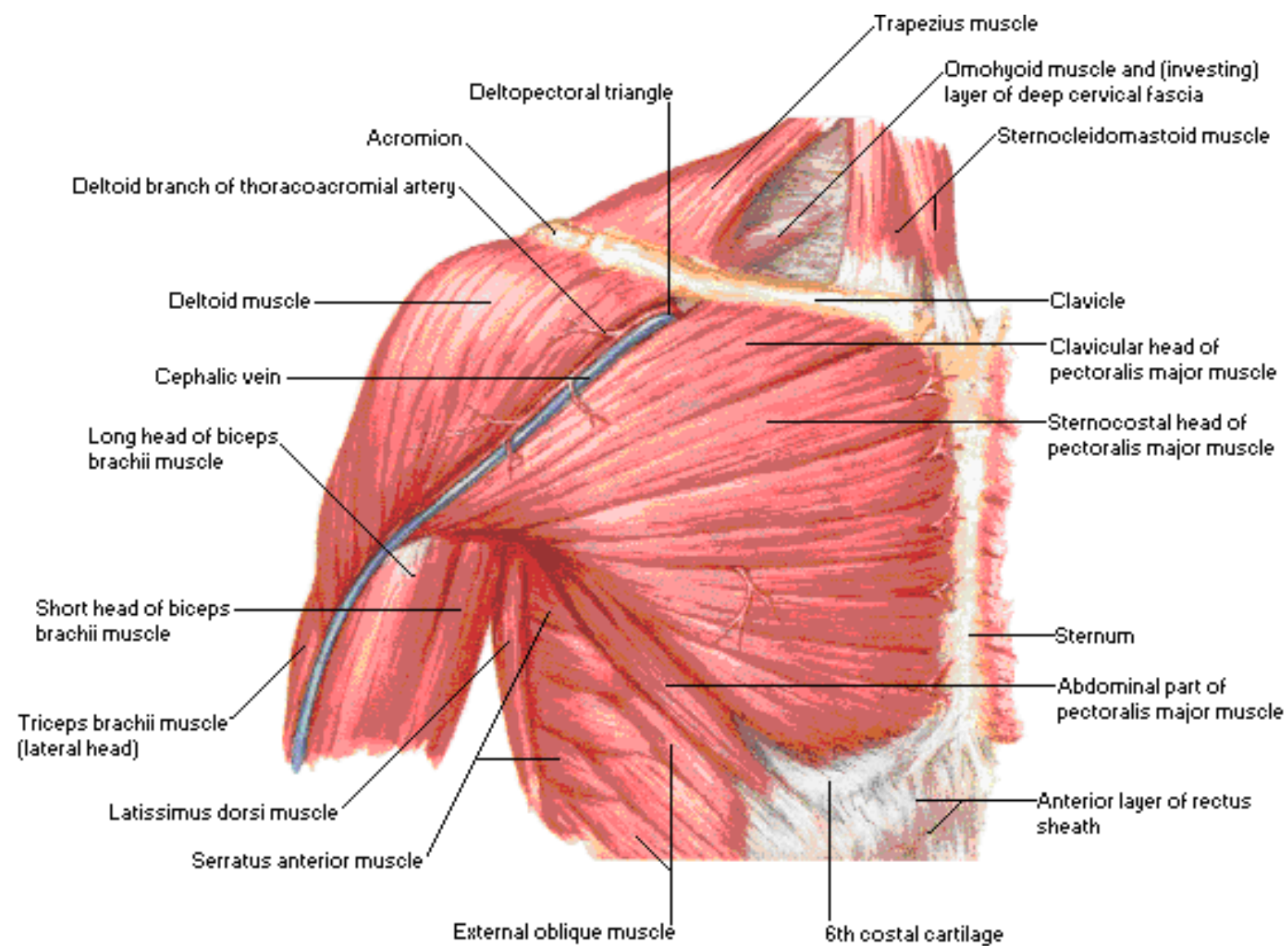

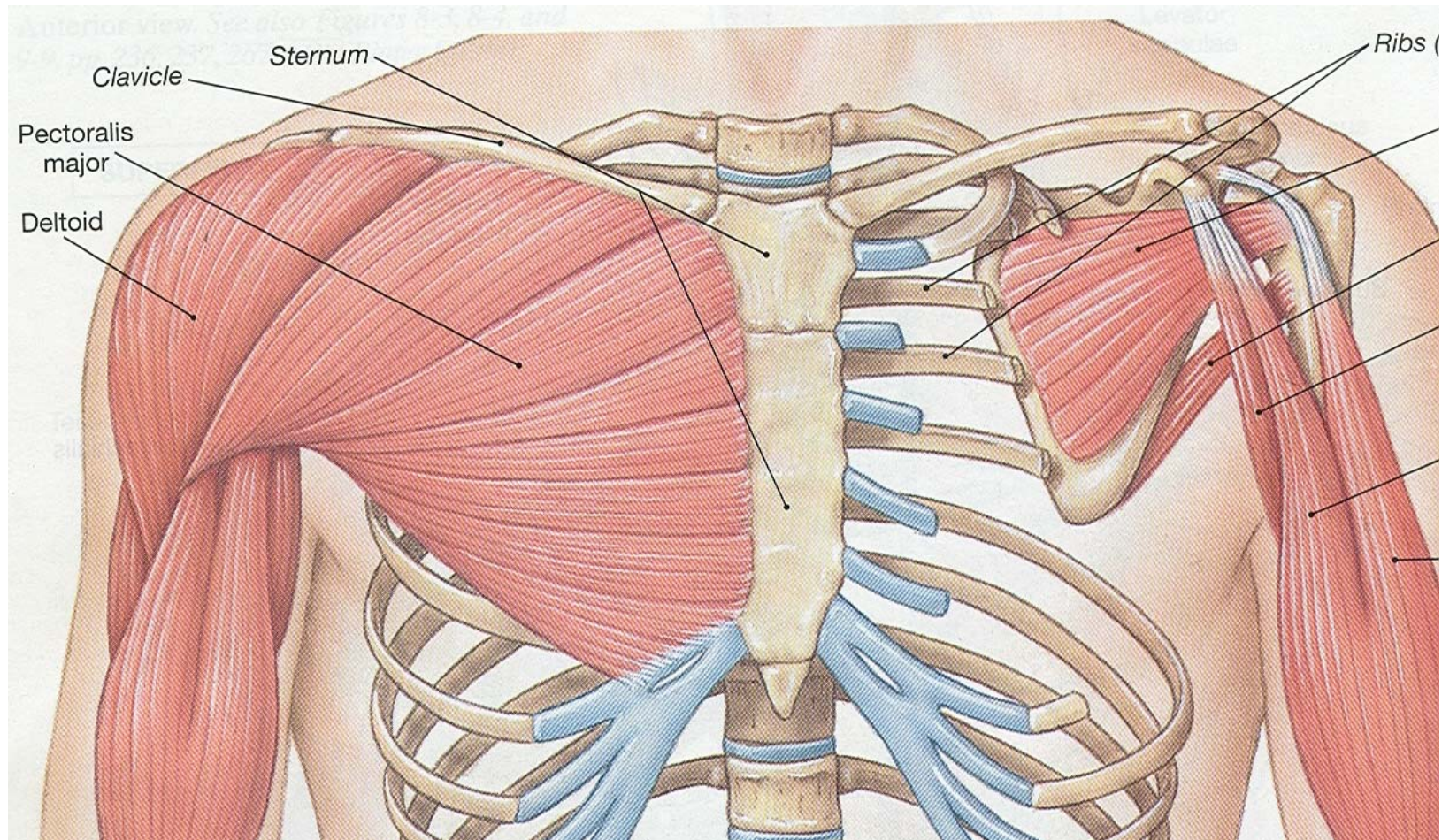

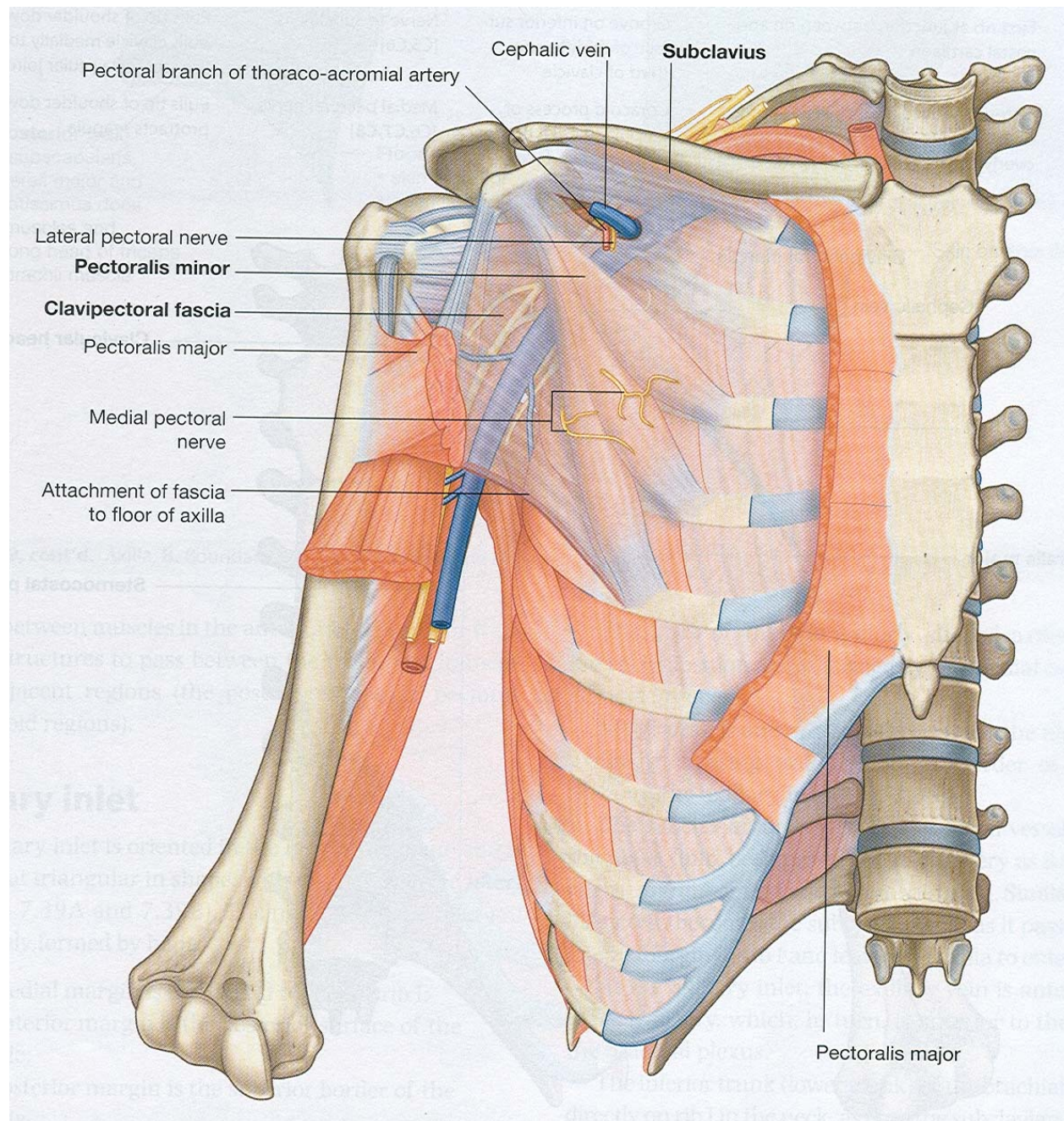

# Pectoral, Clavipectoral and Axillary Fasciae

## Anterior View





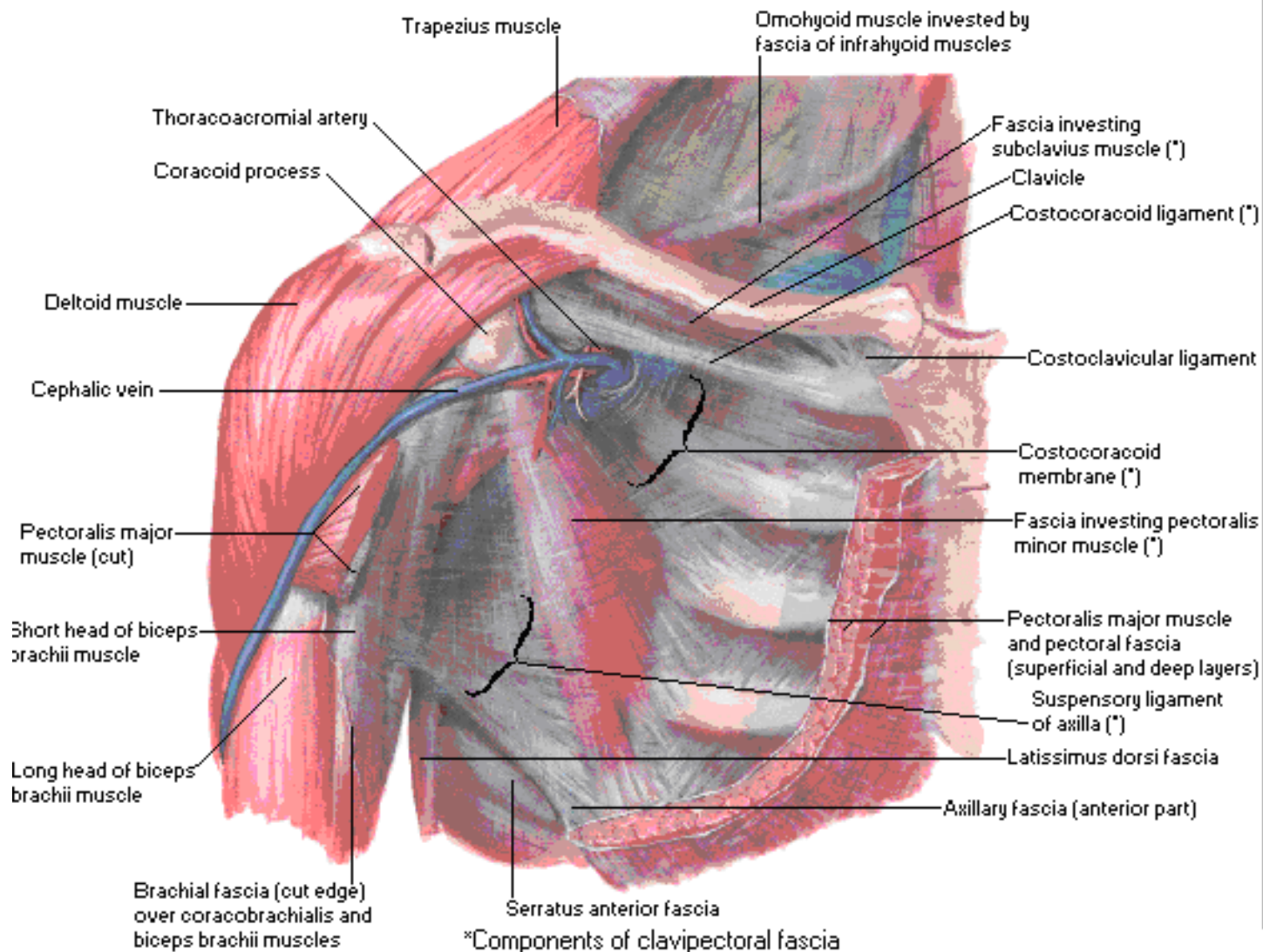

## Pectoral, Clavipectoral and Axillary Fasciae

### Section of Axilla

