

SUBMANDIBULAR REGION

FROM-Body of mandible

TO- Hyoid

CONTAINS:

S/M & S/L GLANDS

SUPRAHYOID M.

EXTRINSIC M. OF TONGUE

LINGUAL & HYPOGLOSSAL
NERVES

S/M GANGLION

LINGUAL & PART OF FACIAL
ARTERIES

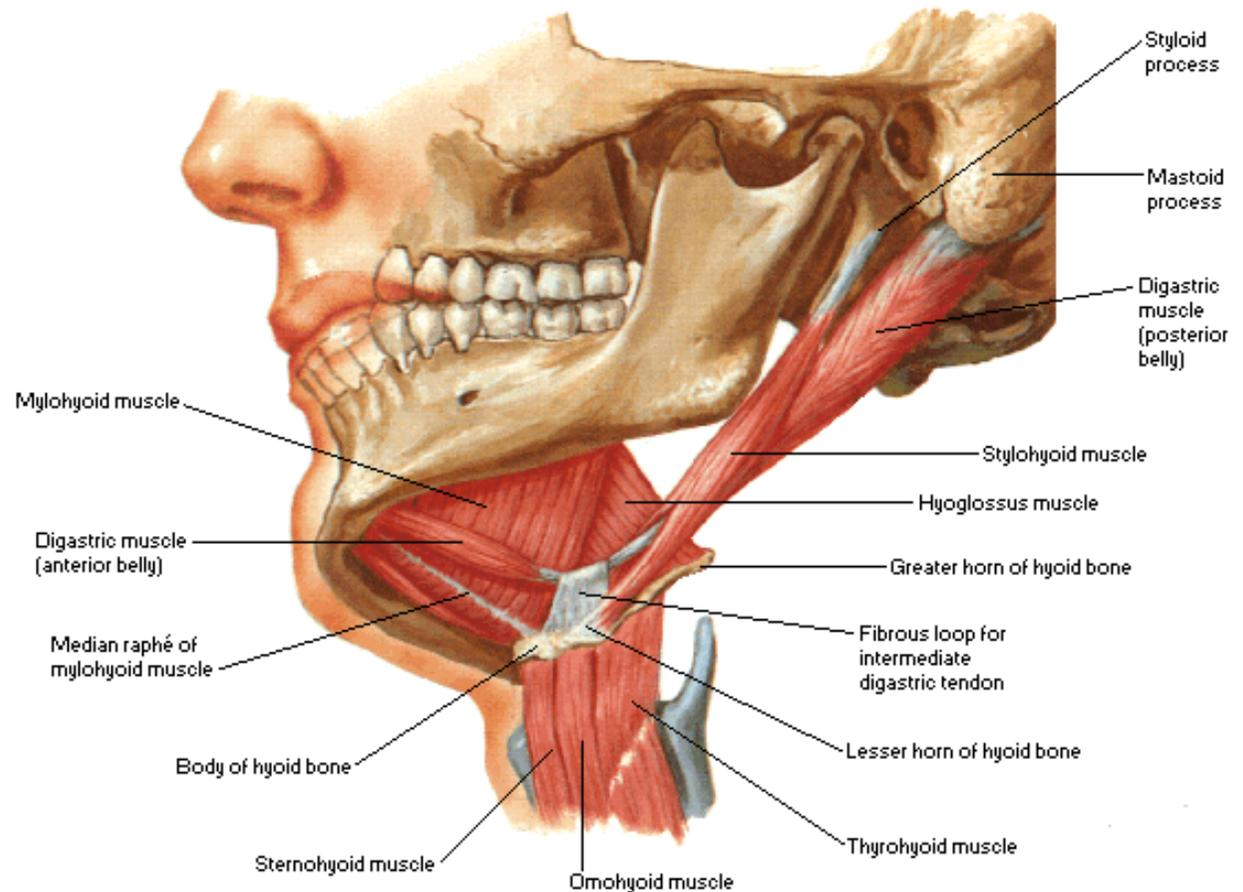

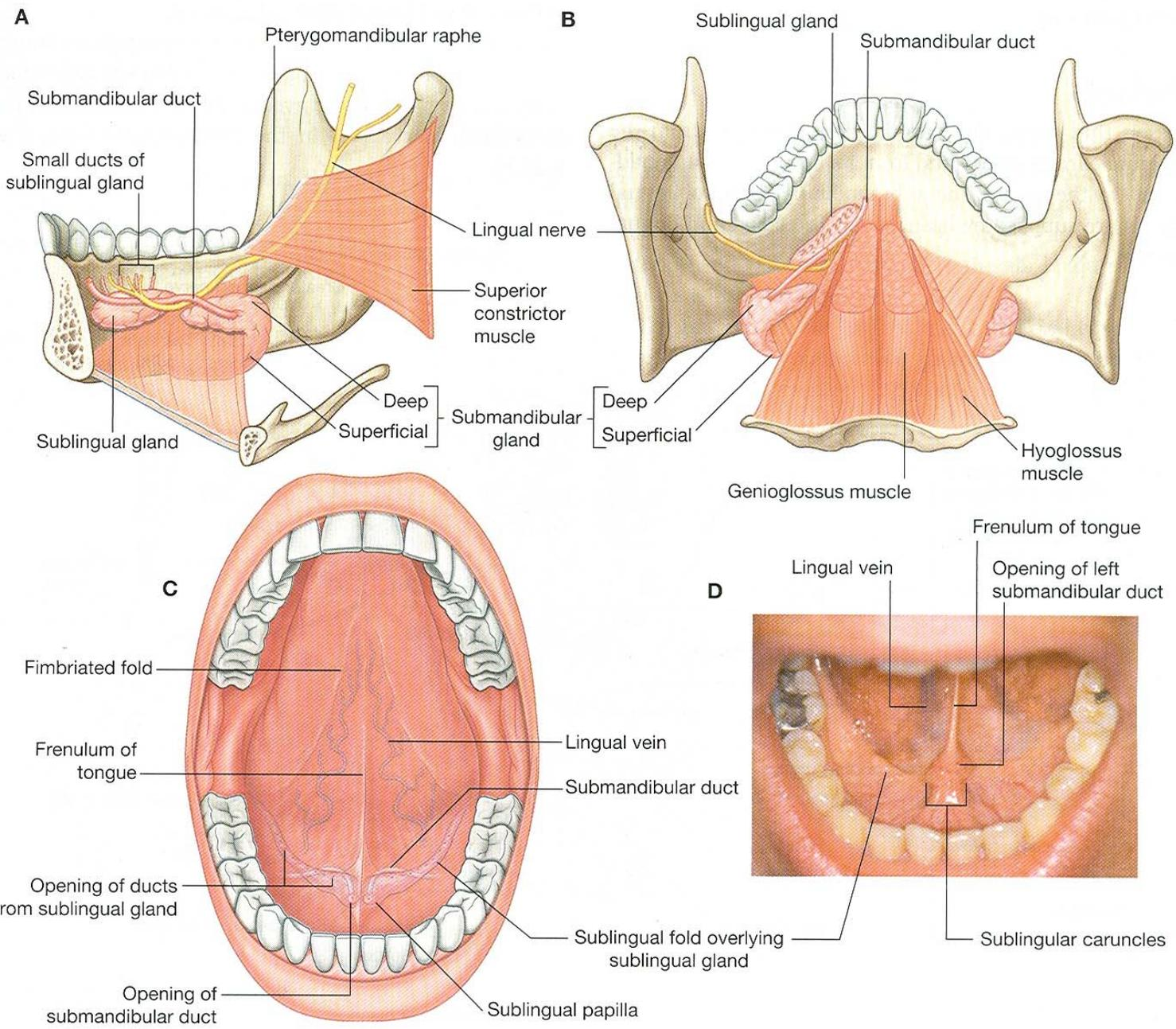

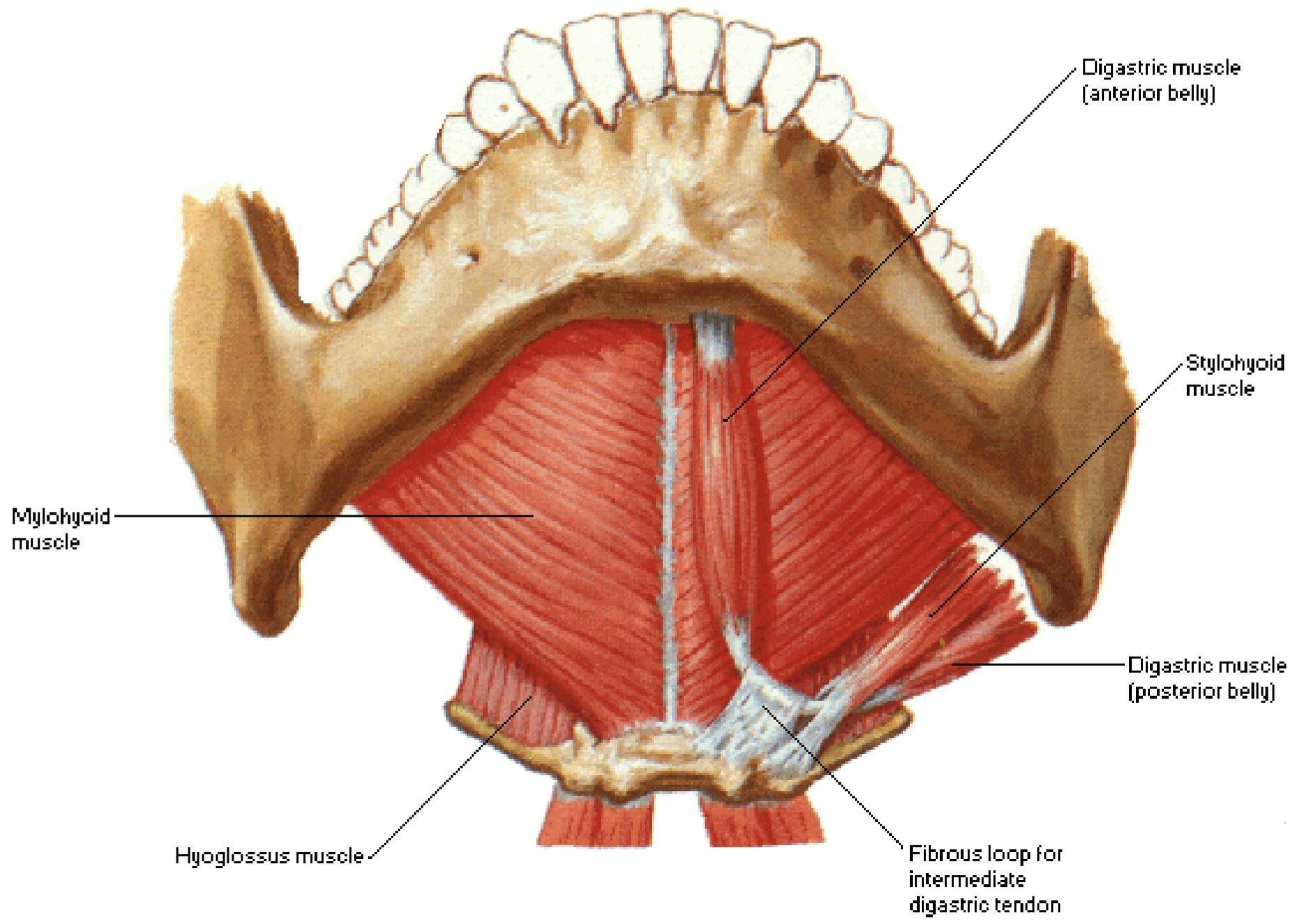

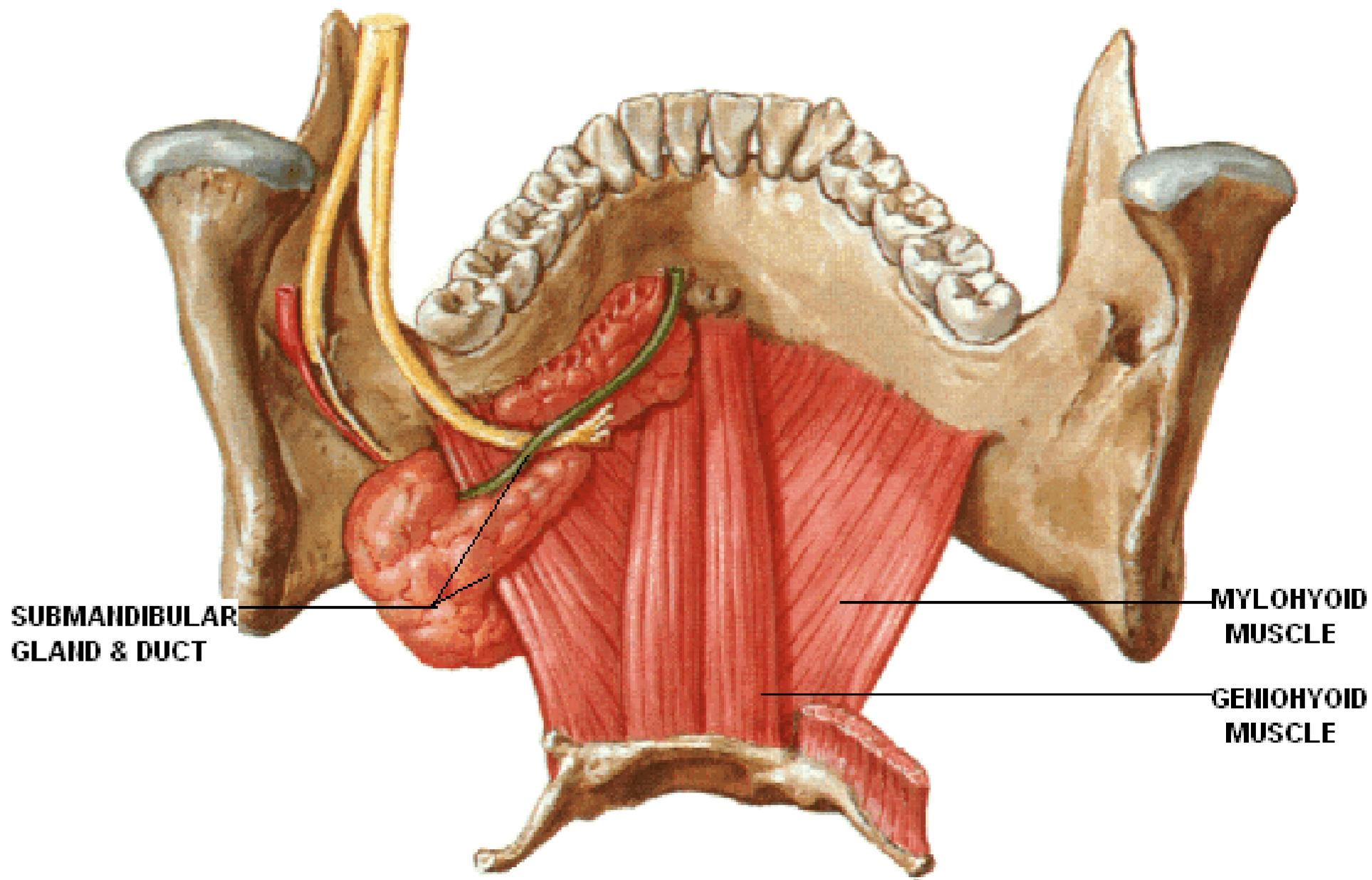

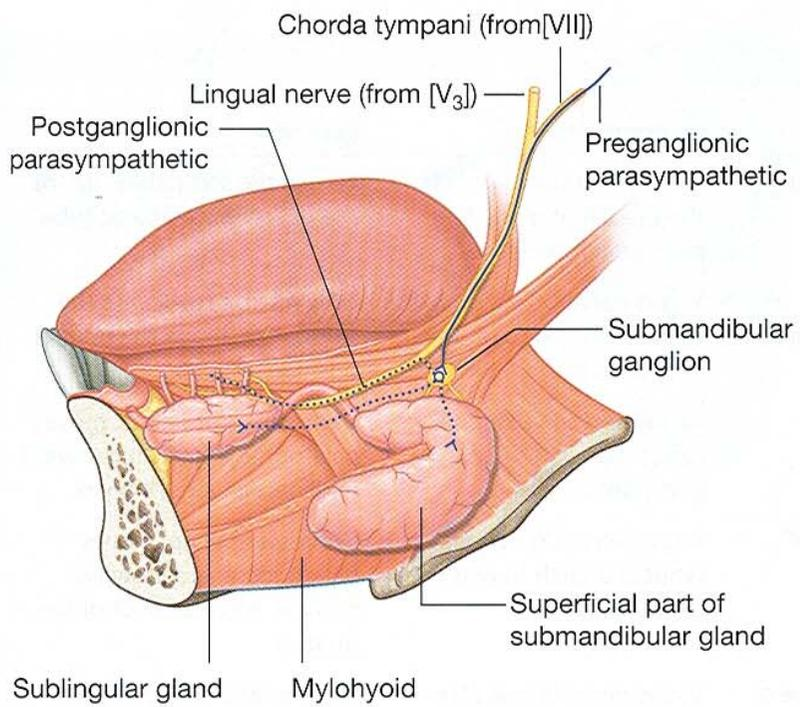

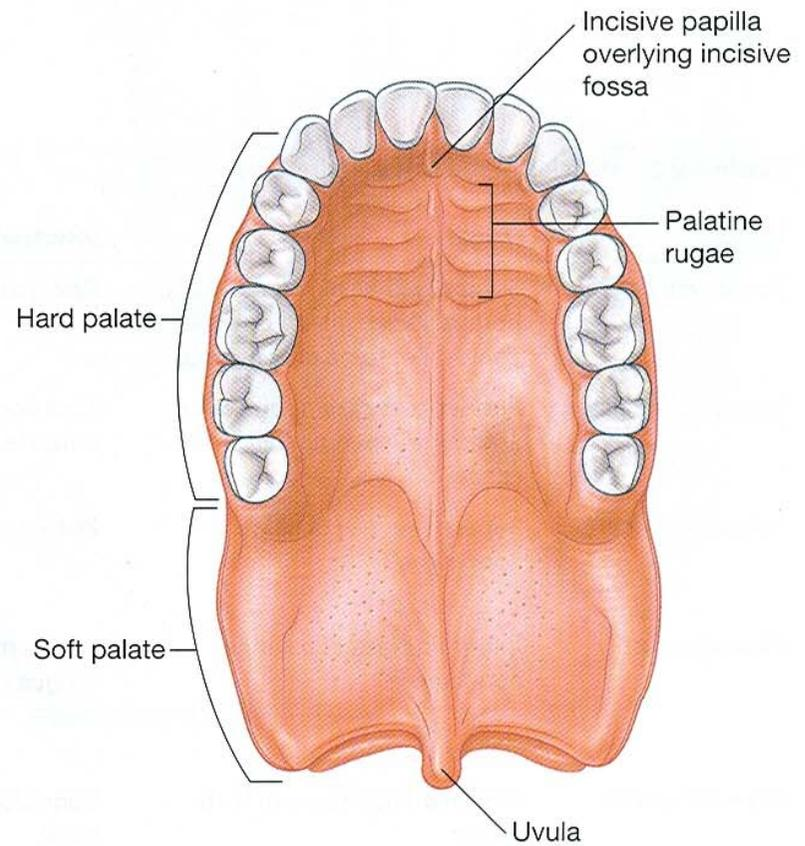

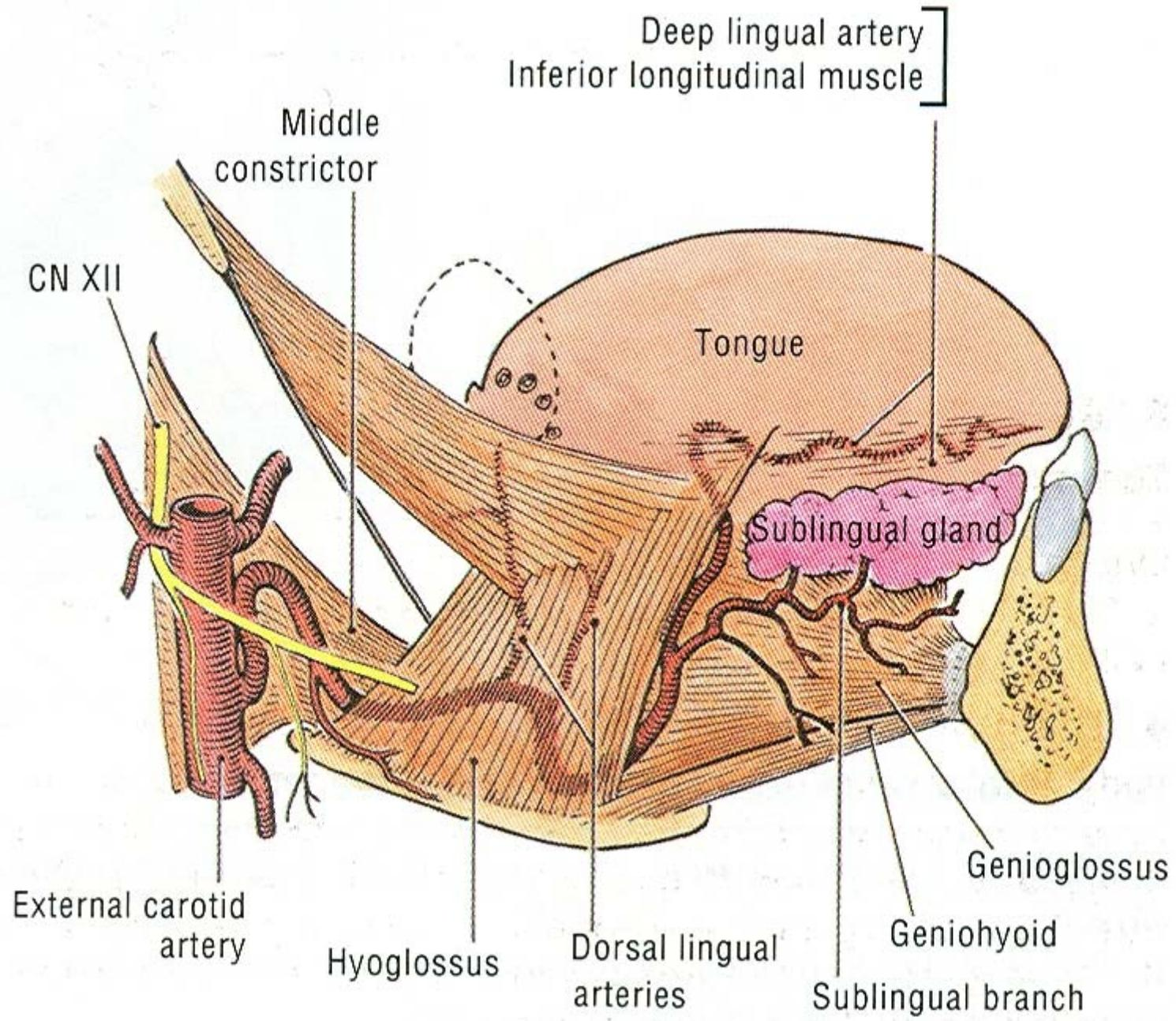

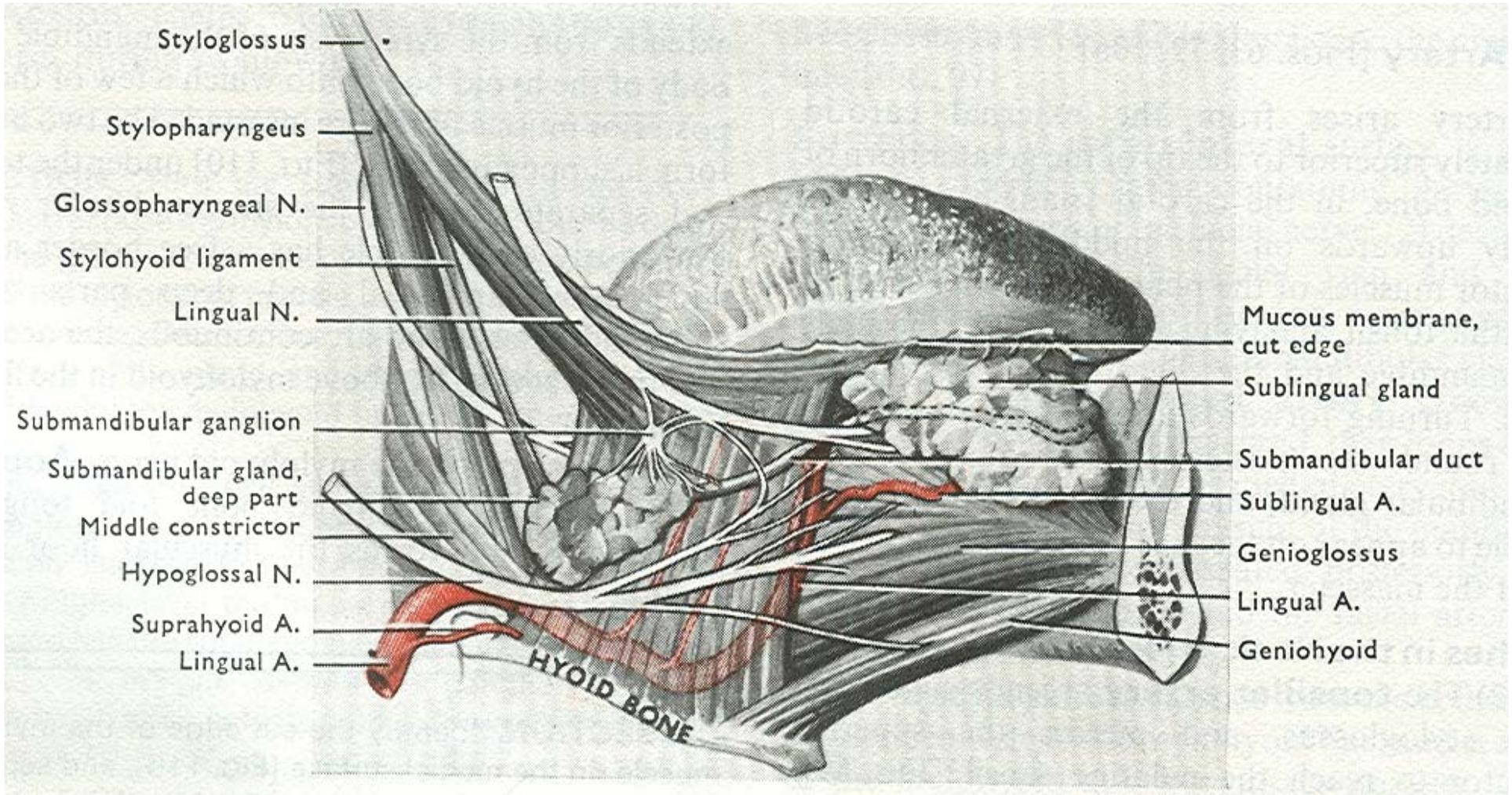

Styloglossus

Stylopharyngeus

Glossopharyngeal N.

Stylohyoid ligament

Lingual N.

Submandibular ganglion

Submandibular gland,
deep part

Middle constrictor

Hypoglossal N.

Suprahyoid A.

Lingual A.

Mucous membrane,
cut edge

Sublingual gland

Submandibular duct

Sublingual A.

Genioglossus

Lingual A.

Geniohyoid

HYOID BONE

