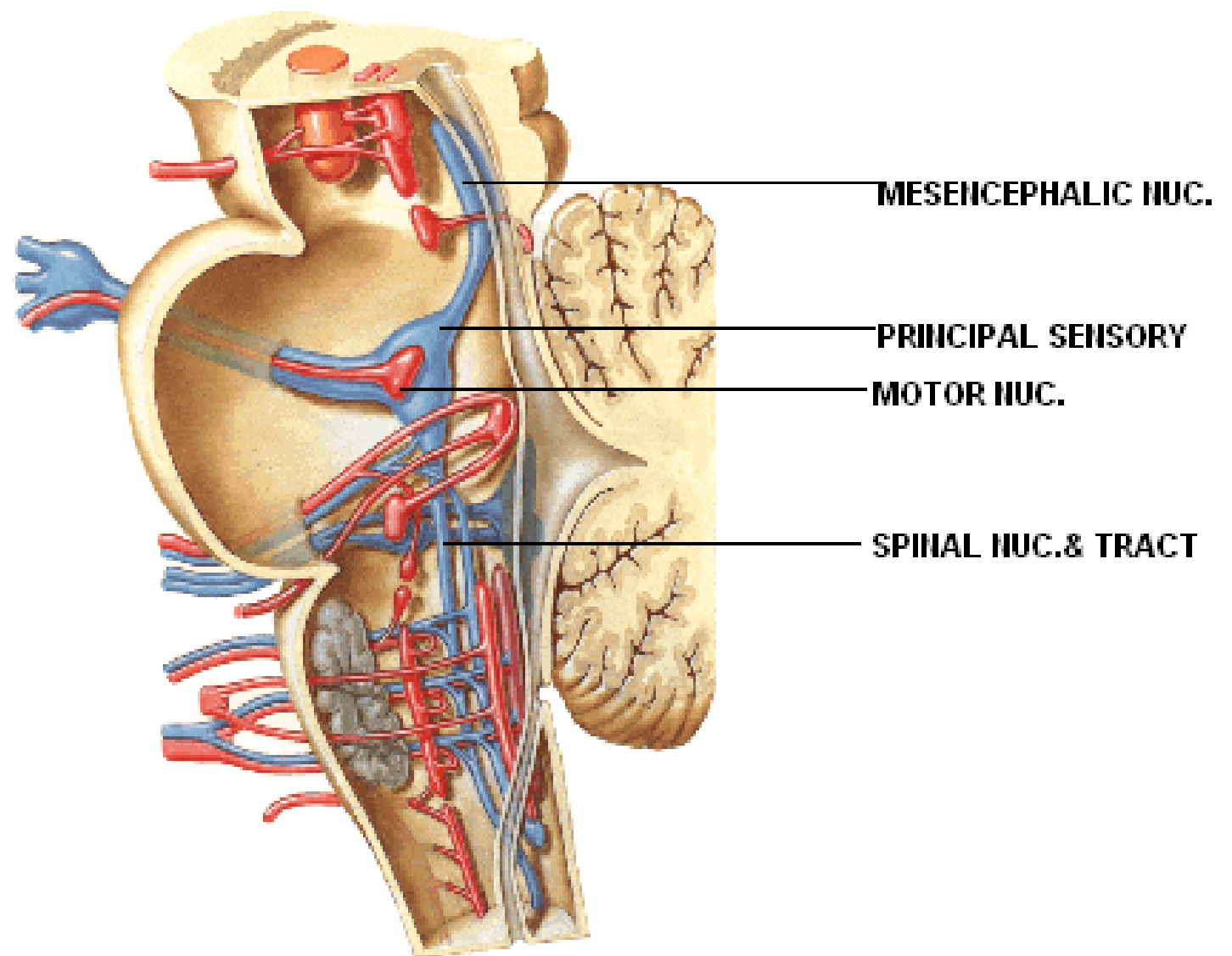
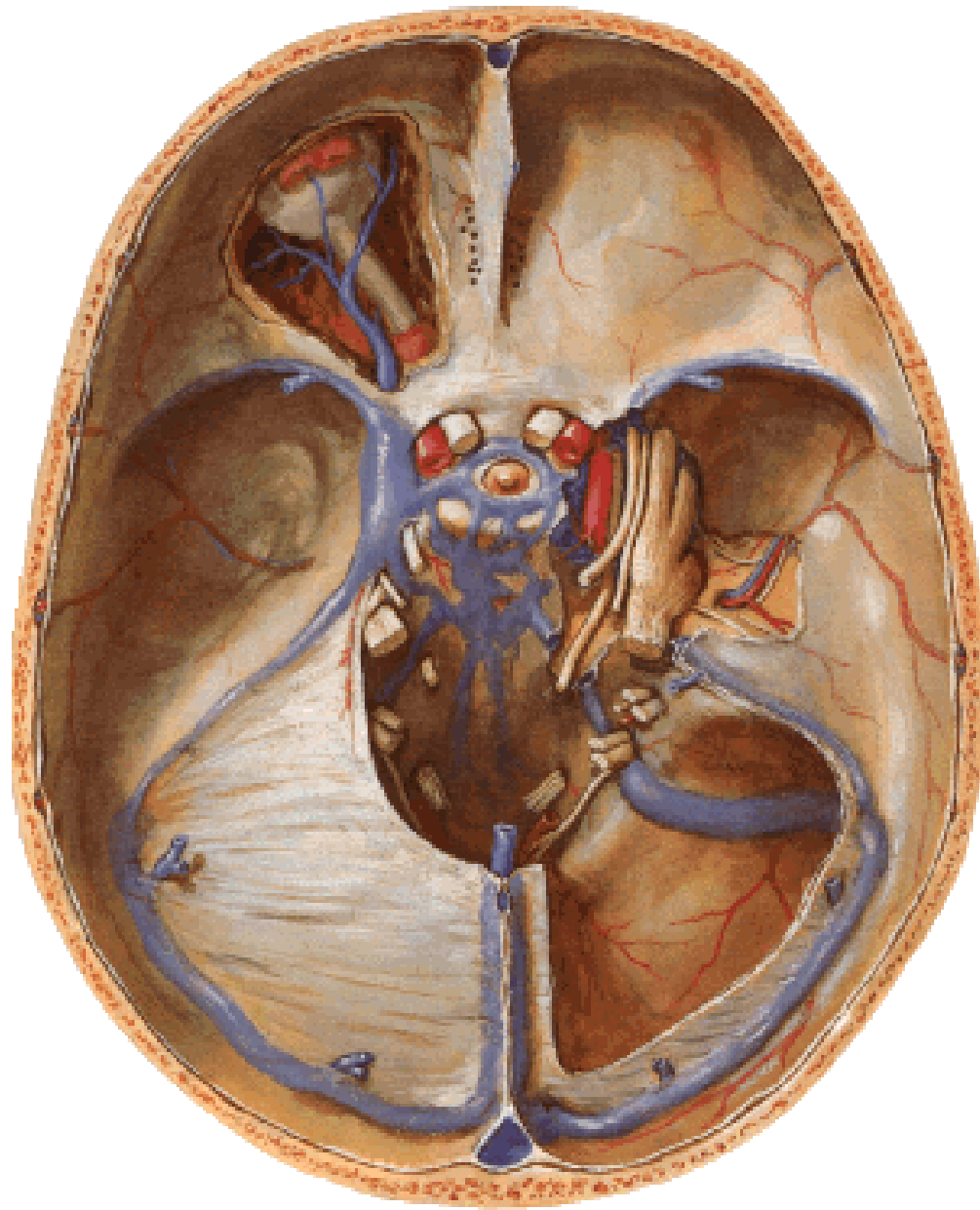
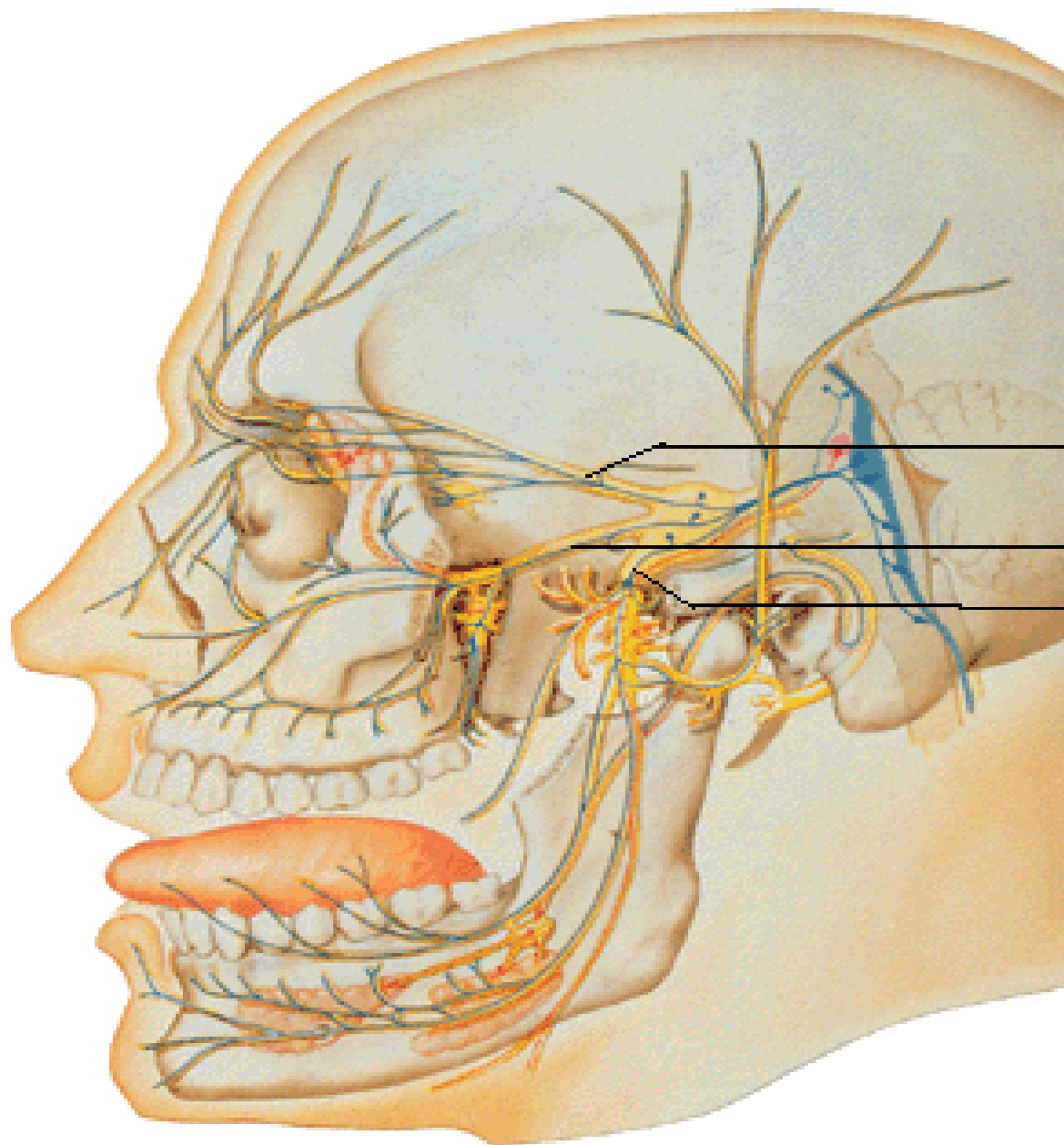








OPHTHALMIC II.

MAXILLARY II.

MANDIBULAR II.

**maxillary n in
foramen rotundum**

**pterygopalatine
ganglion**

